DVT and Pulmonary Embolism: Part I. Diagnosis

DINO W. RAMZI, M.D., C.M., and KENNETH V. LEEPER, M.D., Emory University School of Medicine, Atlanta, Georgia

The incidence of venous thromboembolic diseases is increasing as the U.S. population ages. At least one established risk factor is present in approximately 75 percent of patients who develop these diseases. Hospitalized patients and nursing home residents account for one half of all cases of deep venous thrombosis. A well-validated clinical prediction rule can be used for risk stratification of patients with suspected deep venous thrombosis. Used in combination with D-dimer or Doppler ultrasound tests, the prediction rule can reduce the need for contrast venography, as well as the likelihood of false-positive or false-negative test results. The inclusion of helical computed tomographic venography (i.e., a belowthe-pelvis component) in pulmonary embolism protocols remains under evaluation. Specific combinations of a clinical prediction rule, ventilation-perfusion scanning, and D-dimer testing can rule out pulmonary embolism without an invasive or expensive investigation. A clinical prediction rule for pulmonary embolism is most helpful when it is used with subsequent evaluations such as ventilationperfusion scanning, p-dimer testing, or computed tomography. Technologic advances are improving the resolution of helical computed tomography to allow detection of smaller emboli; however, further study is needed to provide definitive evidence supporting the role of this imaging technique in the diagnosis of pulmonary embolism. D-dimer testing is helpful clinically only when the result is negative. A negative p-dimer test can be used in combination with a clinical decision rule, ventilation-perfusion scanning, and/or helical computed tomography to lower the probability of pulmonary embolism to the point that aggressive treatment is not required. Evidence-based algorithms help guide the diagnosis of deep venous thrombosis and pulmonary embolism. (Am Fam Physician 2004;69:2829-36. Copyright@ 2004 American Academy of Family Physicians.)

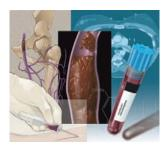

This is part I of a two-part article on DVT and PE. Part II, "Treatment and Prevention," appears in this issue on page 2841.

Members of various medical faculties develop articles for "Practical Therapeutics." This article is one in a series coordinated by the Department of Family and Preventive Medicine at Emory University School of Medicine, Atlanta. Guest editor of the series is Timothy Clenney, M.D.

See page 2745 for definitions of strength-of-recommendation labels.

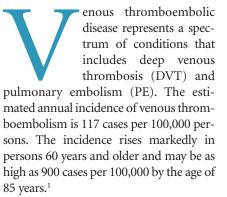

Most clinically important PEs originate from proximal DVT of the leg (popliteal, femoral, or iliac veins).² Upper extremity DVT is less common but also may lead to PE, especially in the presence of a venous catheter. A much less common cause of upper extremity DVT is Paget-Schroetter syndrome (idiopathic upper extremity DVT in young athletes).³

As the U.S. population ages, the medical and economic impact of venous thromboembolic disease is expected to increase. Part I of this two-part article reviews the diagnosis of DVT and PE. Part II⁴ reviews treatment and prevention.

Risk Factors for Venous Thromboembolism

Risk factors for venous thromboembolic disease include increasing age, prolonged immobility, surgery, trauma, malignancy, pregnancy, estrogenic medications (e.g., oral contraceptive pills, hormone therapy, tamoxifen [Nolvadex]), congestive heart failure, hyperhomocystinemia, diseases that alter blood viscosity (e.g., polycythemia, sickle cell disease, multiple myeloma), and inherited thrombophilias.

About 75 percent of patients with venous thromboembolic disease have at least one established risk factor, and one half of all cases of DVT occur in hospitalized patients or nursing home residents.⁵ Inherited thrombophilias can be identified in 24 to 37 percent of patients with DVT and in the majority of patients with familial thrombosis^{6,7} (*Table 1*). One study found that the combination of a lowrisk assessment by a validated clinical prediction rule and a negative second-generation latex agglutination D-dimer test effectively rules out deep venous thrombosis.

TABLE 1 Thrombophilias Identified in Patients Presenting with DVT or PE

Anticoagulant protein deficiency Protein S Protein C Antithrombin Plasminogen Heparin cofactor II Dysfibrinogenemia Combination deficiencies Antiphospholipid antibodies Factor V Leiden mutation (heterozygous) Prothrombin G20210A mutation (heterozygous)⁷

DVT = deep venous thrombosis; PE = pulmonary embolism.

Diagnosis of DVT

When considered alone, the individual clinical features of DVT and PE have low predictive value (about 15 percent).⁸ Classic symptoms of DVT include swelling, pain, and discoloration in the affected extremity. Physical examination may reveal the palpable cord of a thrombosed vein, unilateral edema, warmth, and superficial venous dilation.⁹ Classic signs of DVT, including Homans sign (pain on passive dorsiflexion of the foot), edema, tenderness, and warmth, are difficult to ignore, but they are of low predictive value and can occur in other conditions such as musculoskeletal injury, cellulitis, and venous insufficiency. However, combinations of clinical features in the form of clinical prediction rules can be useful for stratifying patients into risk categories.

An algorithm developed by the Institute for Clinical Systems Improvement (ICSI), an independent nonprofit

collaboration of health care providers and insurance companies, incorporates evidence-based recommendations for the use of pretest clinical probability with prediction rules, D-dimer testing, and imaging in the diagnosis of DVT (*Figure 1*).¹⁰

CLINICAL PREDICTION RULE

A well-validated clinical prediction rule provides a reliable estimate of the pretest probability of DVT (*Table 2*),⁸ which should, in turn, guide the interpretation of subsequent diagnostic tests. The value of various diagnostic tests and imaging studies in predicting the presence of DVT depends on the likelihood of disease in each risk group.^{8,11-14} For example, the same test may rule out disease when it is negative in a low-probability patient but not when it is negative in a high-probability patient. Because many patients have an intermediate probability of venous thromboembolism, clinical judgment continues to be an important factor in making the decision to treat.

D-DIMER TESTS

Available D-dimer tests vary widely in sensitivity and specificity. Therefore, caution must be exercised in interpreting the results of these tests.¹⁵ However, one recent study¹⁶ found that the combination of a low-risk assessment by a validated clinical prediction rule and a negative second-generation latex agglutination D-dimer assay effectively rules out DVT. In another recent study,¹⁴ patients with a Wells clinical prediction rule score of less than 2 points and a negative D-dimer test were less likely to have venous thromboembolism during follow-up than were patients with a negative ultrasound examination (0.4 percent versus 1.4 percent). Note that a positive D-dimer assay does not raise the likelihood of DVT appreciably and therefore has limited clinical value.

DOPPLER ULTRASONOGRAPHY

Doppler ultrasonography is the most widely used modality for evaluating patients with suspected DVT. When used in combination with a clinical prediction rule, ultrasound examination is accurate in predicting the need for anticoagulation. However, a normal ultrasound study in a high-probability patient requires additional investigation before DVT can be ruled out.

Ultrasound assessment has several limitations: its accuracy depends on the operator; it cannot distinguish between an old clot and a new clot; and it is not accurate in detecting DVT in the pelvis or the small vessels of the calf, or in detecting DVT in the presence of obesity or significant edema. Causes of false-positive examinations include superficial phlebitis, popliteal cysts, and abscess.

HELICAL COMPUTED TOMOGRAPHY

With the advent of helical (spiral) computed tomographic (CT) scanning, protocols have emerged that combine CT pulmonary angiography with simultaneous below-the-pelvis CT venography. These "PE protocols" make it convenient to examine the chest and lower extremities simultaneously, without added contrast medium. One of the secondary objectives of the Prospective Investigation of Pulmonary Embolism Diagnosis II (PIOPED II)¹² is to evaluate the diagnostic accuracy of helical CT scanning in patients with DVT.

Helical CT scanning of the legs costs about 50 percent more than compression ultrasonography. In addition, the risk of adverse reactions to contrast agents must be weighed. Currently, insufficient evidence supports the use of CT venography over Doppler ultrasonography for the diagnosis of lower extremity DVT.¹¹

CONTRAST VENOGRAPHY

Although contrast venography is not performed often, it remains the gold standard against which noninvasive studies for DVT are compared. The use of contrast venography is limited by the risk of pain, phlebitis, and hypersensitiv-

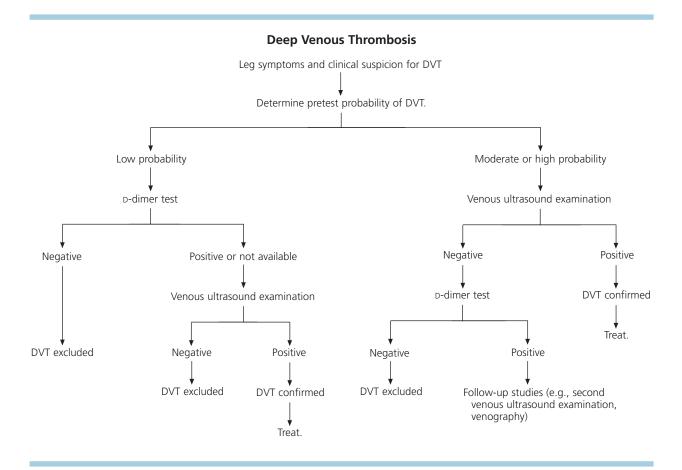

FIGURE 1. Diagnosis of deep venous thrombosis (DVT).

Adapted with permission from Institute for Clinical Systems Improvement. Healthcare guidelines. Venous thromboembolism. Accessed online February 6, 2004, at: http://www.icsi.org/knowledge/detail.asp?catID=29&itemID=202.

TABLE 2 Wells Clinical Prediction Rule for DVT

Clinical feature	Points
Active cancer (treatment within 6 months, or palliation)	1
Paralysis, paresis, or immobilization of lower extremity	1
Bedridden for more than 3 days because of surgery (within 4 weeks)	1
Localized tenderness along distribution of deep veins	1
Entire leg swollen	1
Unilateral calf swelling of greater than 3 cm (below tibial tuberosity)	1
Unilateral pitting edema	1
Collateral superficial veins	1
Alternative diagnosis as likely as or more likely than DVT Total points:	22

DVT = deep venous thrombosis.

Risk score interpretation (probability of DVT): \geq 3 points: high risk (75%); 1 to 2 points: moderate risk (17%); <1 point: low risk (3%).

Adapted with permission from Wells PS, Anderson DR, Bormanis J, Guy F, Mitchell M, Gray L, et al. Value of assessment of pretest probability of deep-vein thrombosis in clinical management. Lancet 1997;350:1796.

ity or toxic reactions to contrast agents. Furthermore, DVT develops in a small number of patients who undergo the procedure. Conditions such as edema or obesity, which impair venous access, may make the test difficult or impossible to perform in approximately 10 percent of patients.¹⁷

IMPEDANCE PLETHYSMOGRAPHY

Impedance plethysmography (IPG) is a noninvasive and highly portable modality that has proved useful in the evaluation of patients with suspected DVT. Serial IPG is less sensitive than previously thought, and it may not detect proximal DVT.¹⁸ Failure to detect this condition is important, because proximal thrombi pose the greatest risk of embolization. Although IPG is popular in some countries, it is highly operator-dependent and relatively unavailable in the United States.

EMERGING TECHNOLOGIES

Magnetic resonance imaging (MRI) appears to be at least as sensitive as ultrasonography in detecting calf and

pelvic DVTs.¹³ These thromboses are difficult to compress with ultrasonography and difficult to visualize with venography. However, MRI is highly operator-dependent, relatively unavailable, and generally more than twice as expensive as ultrasound examination.

Diagnosis of PE

The assessment for PE begins with a careful clinical examination and a determination of risk factors. The chest radiograph, arterial blood gas measurements, and electro-cardiogram (ECG) also can be used to establish a high, intermediate, or low risk of PE.¹⁰

The ICSI algorithm for the diagnosis of PE is presented in *Figure 2*.¹⁰ This algorithm, like the one for DVT (*Figure 1*),¹⁰ incorporates the use of a clinical prediction rule to determine the pretest probability of disease and options for imaging (*Table 3*).¹⁹ The value of a laboratory test or imaging study in predicting the presence of PE depends on the likelihood of disease in each risk group.¹⁹⁻²¹ The clinical prediction rule is most useful when a patient's ventilation-perfusion scan is reported as showing intermediate or high probability.

The presence of DVT can alter the probability of PE. This is especially useful when the helical CT scan is negative or the ventilation-perfusion scan is not diagnostic. The ICSI algorithm¹⁰ describes one rational approach to a complex and confusing area.

CLINICAL PREDICTION RULES

Wells clinical prediction rule for PE produces a point score based on clinical features and the likelihood of diagnoses other than PE.¹⁹ However, Wells rule has been criticized for the subjectivity of the judgment about other diagnoses, a problem that could affect the ability of physicians to apply the rule outside the research setting.

Other clinical prediction rules include the Geneva rule²² and the rule developed in the Prospective Investigative Study of Acute Pulmonary Embolism Diagnosis (PISA-PED).^{23,24} However, the Geneva rule requires an arterial blood gas measurement and a chest radiograph, while the PISA-PED rule requires an ECG. One investigative team has developed rules for explicit use with D-dimer tests,²⁵ and Wells rule has been simplified for use with D-dimer tests.¹⁹

No consensus has emerged on the best clinical prediction rule for PE or the criteria that should be used to judge the performance of the various rules. This article presents

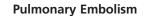

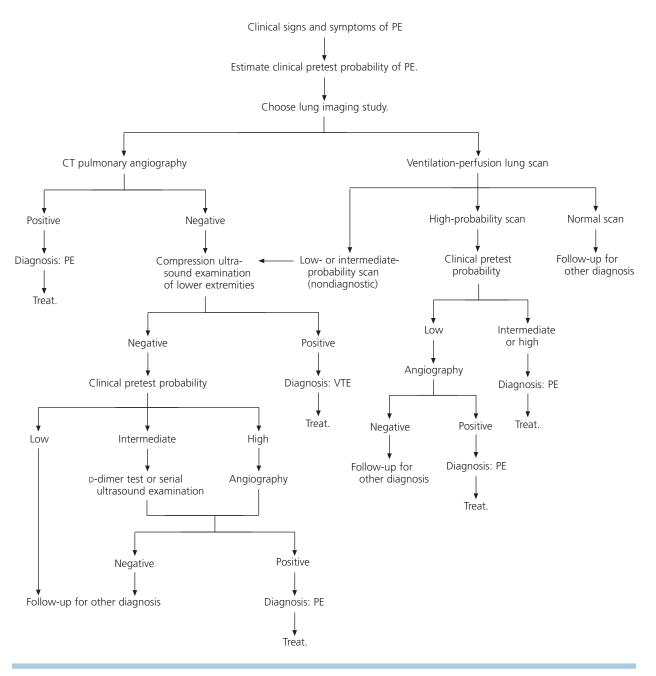

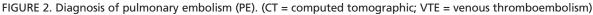

Adapted with permission from Institute for Clinical Systems Improvement. Healthcare guidelines. Venous thromboembolism. Accessed online February 6, 2004, at: http://www.icsi.org/knowledge/detail.asp?catlD=29&itemID=202.

the original Wells clinical prediction rule¹⁹ to help guide physicians when D-dimer testing is not available. This prediction rule is one of the oldest and most frequently used decision rules. A low probability based on the combination of a prediction rule and a negative D-dimer test significantly reduces the probability of PE; however, the development of PE protocols awaits empiric validation.²⁶

In the landmark PIOPED study,²¹ physicians were asked to use clinical judgment alone to categorize their clinical suspicion of PE as high, intermediate, or low. Despite the absence of standard or objective criteria, the PIOPED categorization has been validated, and even the most objective clinical prediction rules perform only marginally better than the physician's subjective assessment.²⁷ Therefore, subjective impression remains a good alternative to the use of a clinical prediction rule.

VENTILATION-PERFUSION SCANNING

For several decades, the ventilation-perfusion scan has been the first-line study in patients with suspected PE. Defects in radioactive tracer uptake from ventilated and perfused areas of the lungs are reported as normal, nearly normal, or indicating a low, intermediate, or high probability of embolus.

A high-probability ventilation-perfusion scan provides sufficient evidence for the initiation of treatment for PE. Likewise, a normal scan should be considered sufficient to exclude PE. Unfortunately, 50 to 70 percent of scans are indeterminate (low or intermediate probability). In the PIOPED study,²¹ 40 percent of patients with confirmed PE

The Authors

DINO W. RAMZI, M.D., C.M., is assistant professor in the Department of Family and Preventive Medicine at Emory University School of Medicine, Atlanta. Dr. Ramzi graduated from McGill University, Montreal, Quebec, and completed graduate training in family medicine at Montreal General Hospital.

KENNETH V. LEEPER, M.D., is section chief of pulmonary and critical care at Crawford W. Long Memorial Hospital, Atlanta, medical director of the Clinical Studies Center at the Atlanta Veterans Affairs Medical Center, and associate professor in the Department of Internal Medicine at Emory University School of Medicine. He is one of the clinical investigators of the multicenter Prospective Investigation of Pulmonary Embolism Diagnosis II trial.

Address correspondence to Dino W. Ramzi, M.D., C.M., Department of Family and Preventive Medicine, Emory University School of Medicine, 4575 N. Shallowford Rd., Atlanta, GA 30338 (e-mail: dramzi@sph. emory.edu) Reprints are not available from the authors.

TABLE 3 Wells Clinical Prediction Rule for PE

Clinical feature	Points
Clinical symptoms of DVT	3
Other diagnosis less likely than PE	3
Heart rate greater than 100 beats per minute	1.5
Immobilization or surgery within past 4 weeks	1.5
Previous DVT or PE	1.5
Hemoptysis	1
Malignancy	1
Total points:	

PE = pulmonary embolism; DVT = deep venous thrombosis.

Risk score interpretation (probability of DVT): >6 points: high risk (78.4%); 2 to 6 points: moderate risk (27.8%); <2 points: low risk (3.4%)

Adapted with permission from Wells PS, Anderson DR, Rodger M, Ginsberg JS, Kearon C, Gent M, et al. Derivation of a simple clinical model to categorize patients' probability of pulmonary embolism: increasing the model utility with the SimpliRED D-dimer. Thromb Haemost 2000;83:418.

had a high-probability ventilation-perfusion scan, 40 percent had an intermediate-probability scan, and 14 percent had a low-probability scan. Note that a low-probability scan does not rule out PE.²¹

HELICAL COMPUTED TOMOGRAPHY

Studies indicate that helical CT scanning detects large PEs, with a sensitivity and specificity of nearly 90 percent for the identification of main and lobar emboli. However, this imaging modality generally is unable to detect smaller PEs.²⁸

One potential advantage of helical CT scanning is its ability to identify an alternative diagnosis in about two thirds of cases in which PE is not present.^{29,30} A potential disadvantage is the identification of suspicious-appearing abnormalities that require further evaluation or even biopsy but actually are benign. Current use of helical CT scanning is determined by its availability. This imaging modality often is used to supplement other diagnostic tests (e.g., ventilation-perfusion scanning) when such tests are nondiagnostic.

At this time, helical CT scanning does not have suffi-

	Strength of Recommendations		
ey clinical recommendations	Strength of recommendation	References	
well-validated clinical prediction rule provides a reliable estimate of the pretest probability of DVT.	А	8,14	
well-validated clinical prediction rule provides a reliable estimate of the pretest probability of PE.	А	19, 22, 25, 27	
ompression ultrasonography should be the initial test in patients with acute symptomatic DVT.	А	10, 17	
D-dimer assay can be used as a negative prediction tool to reduce the need for further studies to rule out DVT.	В	17	

cient resolution to justify its widespread adoption. Moreover, use of the imaging technique has not been unequivocally demonstrated to improve patient outcomes. As thin-collimation CT technology advances and resolution increases to the point that reliable evaluation of subsegmental vessels is possible, helical CT scanning may replace pulmonary angiography as the gold standard in the diagnosis of PE.

One analysis³¹ suggests that in patients with suspected PE, helical CT scanning is as cost-effective as ventilationperfusion scanning and Duplex ultrasound examination of the lower extremity, but only when combined with Ddimer testing. Two recent multicenter trials^{32,33} suggest that helical CT scanning is safe to use for ruling out PE, at least in patients with a low or intermediate clinical probability of embolism. PIOPED II¹² should yield important information about the diagnostic role of helical CT scanning.

D-DIMER TESTS

Use of the new generation of D-dimer tests in combination with the Wells clinical prediction rule is effective in ruling out PE in patients who present to the emergency department.³⁴ A negative D-dimer test may rule out PE in patients with a low to moderate pretest probability of thrombus and a nondiagnostic ventilation-perfusion scan.³⁵

As with DVT,^{8,11-14} it is prudent for physicians to know the specific type of D-dimer test for PE that is offered at their institution and to understand the properties of that test.¹⁹⁻²¹ However, in a general office population, where the pretest probability of PE is lower than it is in an emergency department, the usefulness of the clinical prediction rule in ruling out PE in the low-risk patients declines proportionately.

CHEST RADIOGRAPH AND ECG

In PIOPED,²¹ the ECGs were abnormal in 70 percent of patients with PE and no preexisting cardiovascular disease, but none of the electrocardiographic findings were specific or sensitive. In addition, only 12 percent of patients with PE had a normal chest radiograph. Again, the radiographic abnormalities (atelectasis, pulmonary parenchymal abnormality, pleural effusion, cardiomegaly) were neither specific nor sensitive for PE.

The authors indicate that they do not have any conflicts of interest. Sources of funding: none reported.

The online version of this article contains two tables that summarize risk-stratified performance of tests in DVT and PE and are available online at: http://www.aafp.org/afp/20040615/2829.html.

REFERENCES

- Silverstein MD, Heit JA, Mohr DN, Petterson TM, O'Fallon WM, Melton LJ 3d. Trends in the incidence of deep vein thrombosis and pulmonary embolism: a 25-year population-based study. Arch Intern Med 1998;158:585-93.
- Moser KM, LeMoine JR. Is embolic risk conditioned by location of deep venous thrombosis? Ann Intern Med 1981;94(4 pt 1):439-44.
- 3. Paget J. Clinical lectures and essays. London: Longmans, Green, 1875.
- 4. Ramzi DW, Leeper KV. DVT and pulmonary embolism: Part II. Treatment and prevention. Am Fam Physician 2004;69:2841-8.
- Heit JA, O'Fallon WM, Petterson TM, Lohse CM, Silverstein MD, Mohr DN, et al. Relative impact of risk factors for deep vein thrombosis and pulmonary embolism: a population-based study. Arch Intern Med 2002;162:1245-8.
- Mateo J, Oliver A, Borrell M, Sala N, Fontcuberta J. Laboratory evaluation and clinical characteristics of 2,132 consecutive unselected patients with venous thromboembolism—results of the Spanish Multicentric Study on Thrombophilia (EMET-Study). Thromb Haemost 1997;77:444-51.
- Bauer KA. The thrombophilias: well-defined risk factors with uncertain therapeutic implications. Ann Intern Med 2001;135: 367-73.

- 8. Wells PS, Anderson DR, Bormanis J, Guy F, Mitchell M, Gray L, et al. Value of assessment of pretest probability of deep-vein thrombosis in clinical management. Lancet 1997;350:1795-98.
- Hirsh J, Hull RD, Raskob GE. Clinical features and diagnosis of venous thrombosis. J Am Coll Cardiol 1986;8(6 suppl B):114B-27B.
- Institute for Clinical Systems Improvement. Healthcare guidelines. Venous thromboembolism. Accessed online February 6, 2004, at: http://www.icsi.org/knowledge/detail.asp?catlD=29&itemID=202.
- Peterson DA, Kazerooni EA, Wakefield TW, Knipp BS, Forauer AR, Bailey BJ, et al. Computed tomographic venography is specific but not sensitive for diagnosis of acute lower-extremity deep venous thrombosis in patients with suspected pulmonary embolus. J Vasc Surg 2001;34:798-804.
- Gottschalk A, Stein PD, Goodman LR, Sostman HD. Overview of Prospective Investigation of Pulmonary Embolism Diagnosis II. Semin Nucl Med 2002;32:173-82.
- Fraser DG, Moody AR, Morgan PS, Martel AL, Davidson I. Diagnosis of lower-limb deep venous thrombosis: a prospective blinded study of magnetic resonance direct thrombus imaging. Ann Intern Med 2002;136:89-98.
- Wells PS, Anderson DR, Rodger M, Forgie M, Kearon C, Dreyer J, et al. Evaluation of p-dimer in the diagnosis of suspected deepvein thrombosis. N Engl J Med 2003;349:1227-35.
- Brotman DJ, Segal JB, Jani JT, Petty BG, Kickler TS. Limitations of D-dimer testing in unselected inpatients with suspected venous thromboembolism. Am J Med 2003;114:276-82.
- Bates SM, Kearon C, Crowther M, Linkins L, O'Donnell M, Douketis J, et al. A diagnostic strategy involving a quantitative latex D-dimer assay reliably excludes deep venous thrombosis. Ann Intern Med 2003;138:787-94.
- Tapson VF, Carroll BA, Davidson BL, Elliott CG, Fedullo PF, Hales CA, et al. The diagnostic approach to acute venous thromboembolism. Am J Respir Crit Care Med 1999;160:1043-66.
- Cogo A, Prandoni P, Villalta S, Polistena P, Bernardi E, Simioni P, et al. Changing features of proximal vein thrombosis over time. Angiology 1994;45:377-82.
- Wells PS, Anderson DR, Rodger M, Ginsberg JS, Kearon C, Gent M, et al. Derivation of a simple clinical model to categorize patients' probability of pulmonary embolism: increasing the model's utility with the SimpliRED D-dimer. Thromb Haemost 2000;83:416-20.
- 20. Kline JA, Johns KL, Colucciello SA, Israel EG. New diagnostic tests for pulmonary embolism. Ann Emerg Med 2000;35:168-80.
- The PIOPED Investigators. Value of the ventilation/perfusion scan in acute pulmonary embolism. Results of the Prospective Investigation of Pulmonary Embolism Diagnosis (PIOPED). JAMA 1990;263:2753-9.
- Wicki J, Perneger TV, Junod AF, Bounameaux H, Perrier A. Assessing clinical probability of pulmonary embolism in the emergency ward: a simple score. Arch Intern Med 2001;161:92-7.
- Miniati M, Prediletto R, Formichi B, Marini C, Di Ricco G, Tonelli L, et al. Accuracy of clinical assessment in the diagnosis of pulmonary embolism. Am J Respir Crit Care Med 1999;159:864-71.

- 24. Miniati M, Pistolesi M, Marini C, Di Ricco G, Formichi B, Prediletto R, et al. Value of perfusion lung scan in the diagnosis of pulmonary embolism: results of the Prospective Investigative Study of Acute Pulmonary Embolism Diagnosis (PISA-PED). Am J Respir Crit Care Med 1996;154:1387-93.
- Kline JA, Nelson RD, Jackson RE, Courtney DM. Criteria for the safe use of p-dimer testing in emergency department patients with suspected pulmonary embolism: a multicenter U.S. study. Ann Emerg Med 2002;39:144-52.
- Kline JA, Wells PS. Methodology for a rapid protocol to rule out pulmonary embolism in the emergency department [published correction appears in Ann Emerg Med 2003;42:600]. Ann Emerg Med 2003:42:266-75.
- Chagnon I, Bounameaux H, Aujesky D, Roy PM, Gourdier AL, Cornuz J, et al. Comparison of two clinical prediction rules and implicit assessment among patients with suspected pulmonary embolism. Am J Med 2002;113:269-75.
- Mullins MD, Becker DM, Hagspiel KD, Philbrick JT. The role of spiral volumetric computed tomography in the diagnosis of pulmonary embolism. Arch Intern Med 2000;160:293-8.
- Remy-Jardin M, Remy J, Baghaie F, Fribourg M, Artaud D, Duhamel A. Clinical value of thin collimation in the diagnostic workup of pulmonary embolism. AJR Am J Roentgenol 2000; 175:407-11.
- Kim KI, Muller NL, Mayo JR. Clinically suspected pulmonary embolism: utility of spiral CT. Radiology 1999;210:693-7.
- Perrier A, Nendaz MR, Sarasin FP, Howarth N, Bounameaux H. Cost-effectiveness analysis of diagnostic strategies for suspected pulmonary embolism including helical computed tomography. Am J Respir Crit Care Med 2003;167:39-44.
- 32. Van Strijen MJ, de Monye W, Schiereck J, Kieft GJ, Prins MH, Huisman MV, et al. Single-detector helical computed tomography as the primary diagnostic test in suspected pulmonary embolism: a multicenter clinical management study of 510 patients [published correction appears in Ann Intern Med 2003;139(5 pt 1):387]. Ann Intern Med 2003;138:307-14.
- Musset D, Parent F, Meyer G, Maitre S, Girard P, Leroyer C, et al. Diagnostic strategy for patients with suspected pulmonary embolism: a prospective multicentre outcome study. Lancet 2002; 360:1914-20.
- 34. Wells PS, Anderson DR, Rodger M, Stiell I, Dreyer JF, Barnes D, et al. Excluding pulmonary embolism at the bedside without diagnostic imaging: management of patients with suspected pulmonary embolism presenting to the emergency department by using a simple clinical model and D-dimer. Ann Intern Med 2001; 135:98-107.
- 35. American College of Emergency Physicians (ACEP) Clinical Policies Committee. ACEP Clinical Policies Subcommittee on Suspected Lower-Extremity Deep Venous Thrombosis. Clinical policy: critical issues in the evaluation and management of adult patients presenting with suspected lower-extremity deep venous thrombosis. Ann Emerg Med 2003;42:124-35.