# Acute Ankle Sprain: An Update

DOUGLAS IVINS, M.D., M.S.C.E., University of Oklahoma College of Medicine-Tulsa, Tulsa, Oklahoma

Acute ankle injury, a common musculoskeletal injury, can cause ankle sprains. Some evidence suggests that previous injuries or limited joint flexibility may contribute to ankle sprains. The initial assessment of an acute ankle injury should include questions about the timing and mechanism of the injury. The Ottawa Ankle and Foot Rules provide clinical guidelines for excluding a fracture in adults and children and determining if radiography is indicated at the time of injury. Reexamination three to five days after injury, when pain and swelling have improved, may help with

the diagnosis. Therapy for ankle sprains focuses on controlling pain and swelling. PRICE (Protection, Rest, Ice, Compression, and Elevation) is a well-established protocol for the treatment of ankle injury. There is some evidence that applying ice and using nonsteroidal antiinflammatory drugs improves healing and speeds recovery. Functional rehabilitation (e.g., motion restoration and strengthening exercises) is preferred over immobilization. Superiority of surgical repair versus functional rehabilitation for severe lateral ligament rupture is controversial. Treatment using semirigid supports is superior to using elastic bandages. Support devices provide some protection against future ankle sprains, particularly in persons with a history of recurrent sprains. Ankle disk or proprioceptive neuromuscular facilitation exercise regimens also may be helpful, although the literature supporting this is limited. (Am Fam Physician 2006;74:1714-20, 1723-4, 1725-6. Copyright © 2006 American Academy of Family Physicians.)

▶ Patient information: Handouts on ankle sprains and ankle exercises after a sprain, written by the author of this article, are provided on pages 1723 and 1725, respectively. cute ankle injury is one of the most common musculoskeletal injuries in athletes and sedentary persons, accounting for an estimated 2 million injuries per year and 20 percent of all sports injuries in the United States.<sup>1-3</sup> However, many patients with ankle injuries do not seek medical attention.<sup>4</sup> The most common acute injury is a lateral ankle inversion sprain.<sup>5</sup> Inadequate treatment of ankle sprains can lead to chronic problems such as decreased range of motion, pain, and joint instability.<sup>6</sup>

#### **Risk Factors**

There is limited evidence concerning risk factors for ankle injuries.<sup>1</sup> A history of previous ankle sprain has been cited as a common risk factor. A prospective study of recreational basketball players demonstrated that a history of ankle sprain was a moderate risk factor for ankle injury sustained during play; wearing shoes with air cells and inadequate stretching also could play a role.<sup>4</sup> Reported prevalence of ankle injury varies among sports and is highest in basketball, ice skating, and soccer.<sup>7</sup>

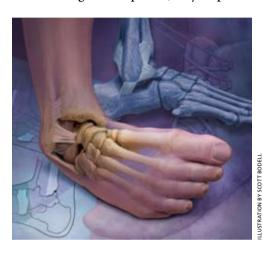

There appears to be no relationship between the type of sport and risk of ankle injury in collegiate athletics (at least among men).<sup>8</sup> However, an athlete's sex, foot type, and generalized joint laxity may affect his or her risk of ankle injury.<sup>1,8</sup>

Limited ankle dorsiflexion in children may increase the risk of ankle injury.<sup>9</sup> However, the role of other physical parameters (e.g., height, weight, limb dominance, ankle joint laxity, postural sway) is unclear.<sup>7</sup>

## Diagnosis

The typical ankle sprain is an inversion injury that occurs in the plantar-flexed position. Ankle sprains can be classified as grade I to III, depending on the severity of the injury (*Table 1*).<sup>5</sup> The most easily injured ligaments (*Figure 1*) are the lateral stabilizing ligaments (i.e., anterior talofibular, calcaneofibular, and posterior talofibular).<sup>5</sup> High ankle (syndesmotic) sprains are caused by dorsiflexion and eversion of the ankle with internal rotation of the tibia; this can injure posterior and anterior tibiofibular ligaments.

Clinical recommendation	Evidence Rating	References
Nonsteroidal anti-inflammatory drugs help reduce swelling and pain after ankle injuries and may decrease the time it takes for the patient to return to usual activities.	В	19, 20
Semirigid or lace-up ankle supports are recommended as a functional treatment for ankle injuries.	В	22
Use of semirigid or lace-up ankle supports is an option to decrease the risk of recurrent ankle injury, especially in patients with a history of recurrent sprains.	В	28, 29
Graded exercise regimens, especially those involving proprioceptive elements such as ankle disk training, are recommended to help reduce the risk of ankle sprain.	В	28, 30

A = consistent, good-quality patient-oriented evidence; B = inconsistent or limited-quality patient-oriented evidence; C = consensus, disease-oriented evidence, usual practice, expert opinion, or case series. For information about the SORT evidence rating system, see page 1666 or http://www.aafp.org/afpsort.xml.

#### HISTORY AND PHYSICAL EXAMINATION

Physicians should ask patients with ankle injuries about the mechanism and timing of the injury and if the patient has a history of recurrent sprains. Urgent evaluation is recommended for patients with a high level of pain, rapid onset of swelling, coldness or numbness in the injured foot, inability to bear weight, or a complicating condition (e.g., diabetes).<sup>10</sup> Reexamining the patient three to five days after injury is important in distinguishing partial tears from frank ligament ruptures.<sup>11</sup> Excessive swelling and pain can limit an examination up to 48 hours after injury.

Key physical examination findings associated with more severe grade III sprains include swelling, hematoma, pain on palpation, and a positive anterior drawer test. A systematic review showed that 96 percent of patients with all four of these findings had a lateral ligament rupture compared with only 14 percent of patients without all of these findings.<sup>11</sup> Three clinical trials showed that the presence of these findings on physical examination is similar to arthrography in identifying lateral ligament rupture.<sup>11</sup>

The anterior drawer test (*Figure 2*) can detect excessive anterior displacement of the talus onto the tibia. If the anterior talofibular ligament is torn, the talus will subluxate anteriorly compared with the unaffected ankle. A crossed-leg test (*Figure 3*) can detect a high ankle sprain. This injury is indicated if pressure applied to the medial side of

the knee produces pain in the syndesmosis area.<sup>12</sup> The inversion stress test or talar tilt (*Figure 4*) can detect calcaneofibular ligament instability.<sup>6</sup> No definite end point or unilateral joint laxity suggests a grade III ankle sprain.

#### OTTAWA ANKLE AND FOOT RULES

The Ottawa Ankle and Foot Rules (*Figure* 5) can reduce unnecessary radiography in children and adults.<sup>13</sup> A systematic review validated the usefulness of the rules in predicting the need for radiography.<sup>13</sup> The review included 12 studies assessing the ankle, eight assessing the foot, 10 assessing both, and six assessing the use of the rules in children.<sup>13</sup> The rules missed fracture in only 47 out of 15,581 patients (0.3 percent). Therefore, the rules correctly ruled out fracture, without using radiography, in 299 out of 300 patients.

Grades of Ankle Sprain				
Sign/symptom	Grade I	Grade II	Grade III	
Ligament tear	None	Partial	Complete	
Loss of functional ability	Minimal	Some	Great	
Pain	Minimal	Moderate	Severe	
Swelling	Minimal	Moderate	Severe	
Ecchymosis	Usually not	Common	Yes	
Difficulty bearing weight	None	Usual	Almost always	

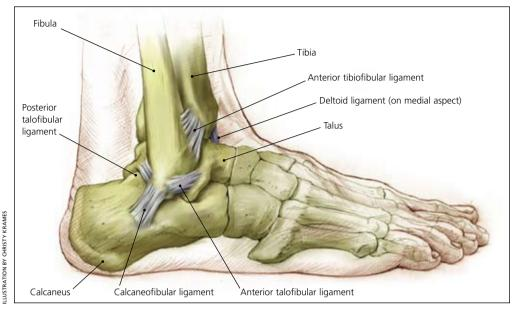

Figure 1. Lateral view of the ankle and ligaments that maintain articulation.

Although the rules are designed for high sensitivity, their specificity is highly variable, ranging from 10 to 79 percent. Variability in clinical skill, setting, and patient recall may influence the number of unnecessary radiographs that are avoided.

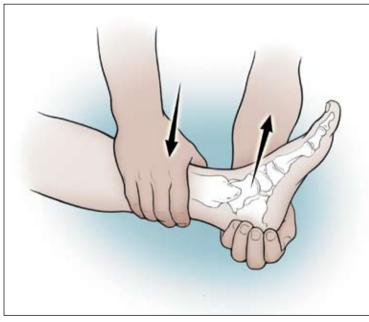

Figure 2. Anterior drawer test to assess the integrity of the anterior talofibular ligament. If the ligament is torn, the talus will subluxate anteriorly compared with the unaffected ankle.

# Treatment

The immediate goals of treating acute ankle sprain are to decrease pain and swelling and protect ankle ligaments from further injury.<sup>14</sup> The PRICE (Protection, Rest, Ice, Compression, Elevation) treatment protocol for acute ankle injury is commonly used. The protocol includes elevating the ankle and protecting it with a compressive device. Ice is applied to the injured ankle, and the patient is advised to rest for up to 72 hours to allow the ligaments to heal.

## CRYOTHERAPY

The American Academy of Family Physicians, the American Academy of Orthopedic Surgeons, and others recommend cryotherapy for ankle sprains, and there appears to be no strong evidence against this therapy.<sup>15</sup> Direct application of cryotherapy helps reduce edema and probably helps decrease pain and recovery time.<sup>16</sup> A systematic review of small, limited-quality studies evaluated cryotherapy for acute soft-tissue injuries and showed wide variations in the use and timing of the therapy.<sup>17</sup> Cryotherapy with exercise may be somewhat beneficial, although the value of this therapy alone is unclear.<sup>17</sup>

One study of compression with cryotherapy for inversion ankle sprains suggests that patients with focal compression recover function earlier, but the study was too small to draw definitive conclusions.<sup>18</sup> Heat is not recommended for the treatment of acute ankle injury.

## NONSTEROIDAL ANTI-INFLAMMATORY DRUGS

Controlled trials of nonsteroidal anti-inflammatory drugs (NSAIDs; e.g., piroxicam [Feldene], celecoxib [Celebrex], naproxen [Naprosyn]) in patients with ankle sprain showed that, compared with placebo, NSAIDs were associated with improved pain control and function, decreased swelling, and more rapid return to activity.<sup>19,20</sup> A randomized controlled trial compared piroxicam with placebo in 364 Australian army recruits with ankle sprains.<sup>19</sup> Participants who took piroxicam experienced less pain, had increased exercise endurance, and were able to return to duty more quickly.19 A placebo-controlled trial comparing celecoxib and naproxen revealed similar improvements in level of pain and ankle function in patients with ankle sprains.<sup>20</sup>

#### FUNCTIONAL TREATMENT

Although the overall quality of studies on functional treatment is somewhat limited, a systematic review of 21 trials (2,184 total participants) showed that functional treatment is superior to immobilization for treatment of ankle sprains.<sup>21</sup> Five of the trials showed that, compared with immobilization, more patients undergoing functional treatment returned to sports during the study period, and two trials showed that these patients returned to sports 4.6 days sooner (95% confidence interval [CI], 1.5 to 7.6). Seven of the trials showed that patients undergoing functional treatment returned to work 7.1 days sooner than those treated with immobilization (95% CI, 5.6 to 8.7).<sup>21</sup> Although the extent and type of benefit associated with functional treatment varied among individual studies, no benefits were seen with immobilization.

Functional treatment usually consists of three phases: (1) the PRICE protocol is initiated within 24 hours of injury to minimize pain and swelling and limit the spread of injury; (2) exercises to restore motion and strength usually begin within 48 to 72 hours of injury (see accompanying patient handout for exercise descriptions); and (3) endurance training, sport-specific drills, and training to improve balance begin when the second phase is well underway.

#### ANKLE SUPPORT

A Cochrane review showed that lace-up or semirigid supports are more effective for ankle injury than tape or elastic bandages.<sup>22</sup> The review identified nine trials (892 total participants) that evaluated different methods of ankle support.<sup>22</sup> When compared with the elastic bandage, the semirigid ankle support resulted in a shorter time to return to sports<sup>23</sup> and to work<sup>22</sup> and less ankle instabil-

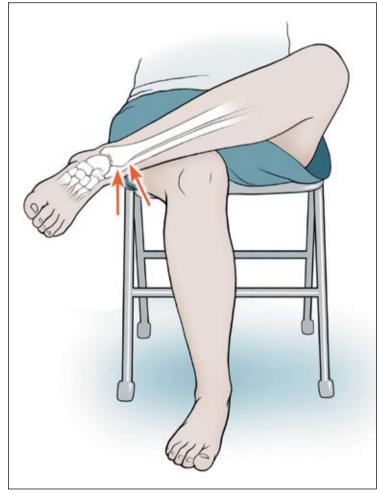

**Figure 3.** Crossed-leg test to detect high ankle (syndesmotic) sprain. A high ankle sprain will cause pain in the syndesmosis area (*arrows*) when pressure is applied to the medial side of the knee.

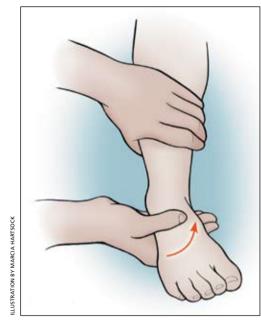

Figure 4. Inversion stress test or talar tilt to assess the integrity of the calcaneofibular ligament.

ity.<sup>24</sup> The lace-up ankle support significantly decreased persistent swelling at short-term follow-up compared with the semirigid ankle support, taping, or bandaging.<sup>22</sup> More skin irritation was reported with taping than with the other methods.<sup>22</sup>

## SURGERY

Surgery versus conservative treatment for acute lateral ankle ligament sprain is controversial. A Cochrane review comparing surgical repair with a variety of conservative treatments analyzed 17 trials (1,950 total participants).<sup>25</sup> Surgery was more favorable than conservative treatment in time to return to sports, pain, and functional instability. However, these differences were not seen when adjustments were made for the quality of studies.<sup>25</sup> Overall pooled results of 11 clinical trials from the review showed no difference between surgery and conservative treatment in recurrence of ankle sprains; however, time to return to work was longer after surgery.<sup>25</sup> Direct comparisons between treatment methods were difficult because of the variations in the quality of the trials.

A prospective trial followed patients with ankle ligament ruptures who were randomized to receive functional or surgical treatment.<sup>26</sup> After eight years, fewer patients who had surgery reported residual pain (relative risk [RR] = 0.64; 95% CI, 0.41 to 1.0), chronic ankle instability (RR = 0.62; 95% CI, 0.42 to 0.92), and recurrent sprains (RR = 0.54; 95% CI, 0.41 to 0.72).<sup>26</sup> However, this trial was limited to a single health care center. There is no consensus on whether surgery is better than functional treatment for ankle injuries, although surgery may be most beneficial for patients with severe ruptures.

# THERAPEUTIC ULTRASONOGRAPHY

Therapeutic ultrasonography appears to have no value in the treatment of acute ankle sprain. A Cochrane review examined five trials (572 total participants), although only one trial was high quality.<sup>27</sup> None of the placebocontrolled trials demonstrated a difference between true and sham ultrasonography for any outcome measure after seven to 14 days.<sup>27</sup>

# Prevention

Exercise regimens and external ankle supports usually are recommended to prevent ankle sprain. A Cochrane review identified 14 trials (8,279 total participants) that evaluated exercise training regimens and a variety of support devices.<sup>28</sup> The review showed a 47 percent relative reduction in ankle sprains in persons who used an external ankle support and participated in high-risk sporting activities (95% CI, 40.0 to 69.0).<sup>28</sup> This reduction was greatest for those with a history of recurrent sprains, although the therapy was beneficial even in those without a prior sprain. There was no change in the severity of ankle sprains or incidence of other leg injuries. There was some evidence that ankle disk training exercises reduced the risk of recurrent ankle sprains.28

Another review examined the effectiveness of taping and bracing in preventing recurrent ankle sprain.<sup>29</sup> Taping was more expensive than bracing, primarily because of the time needed to apply it in the sports setting. Lace-up bracing (air cast) was beneficial for persons with previous ankle sprain. The studies were limited to athletic young

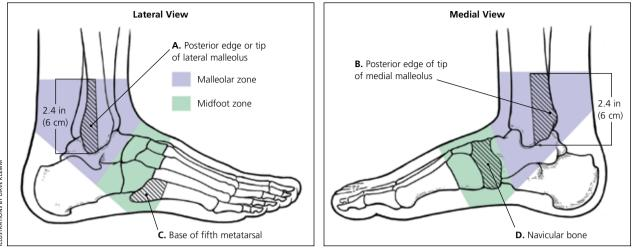

LUSTRATIONS BY DAVE KLEMM

Figure 5. Ottawa Ankle and Foot Rules. Ankle radiography is indicated only if a patient has pain in the malleolar zone and any of the following findings: bone tenderness at A or B or the inability to bear weight (four steps) immediately after injury and in the emergency department or physician's office. Foot radiography is indicated only if a patient has pain in the midfoot zone and any of the following findings: bone tenderness at C or D or the inability to bear weight (four steps) immediately after injury and in the emergency department or physician's office.

adults, and the results are not necessarily applicable in older patients, children, or persons who are inactive.29

Individual studies also have evaluated proprioceptive neuromuscular facilitation exercises or training regimens for injury prevention. A prospective study of Dutch volleyball players receiving proprioceptive balance board training showed significantly fewer ankle sprains in the intervention group compared with those participating in usual exercise (one fewer sprain per 2,500 playing hours).<sup>30</sup> This difference only was observed in players with previous ankle sprains, and the intervention group had more overuse knee injuries.<sup>30</sup> Another study included 92 patients presenting to Scandinavian emergency departments who received ankle rehabilitation training or usual care.<sup>31</sup> After one year, fewer participants in the training group had reinjured their ankles (two out of 29 versus 11 out of 38 patients). Many patients were lost to follow-up, however.<sup>31</sup>

The author thanks the following for their help in the preparation of the manuscript: Lamont Cavanagh, M.D., C.A.Q., University of Oklahoma (OU)-Tulsa, Department of Family Medicine: Michael Hagen, M.D., American Board of Family Medicine and Assessment Technologies, Inc.; John Tipton, M.D., OU-Tulsa, Department of Family Medicine; Heather

Vice, R.N., B.S.N., M.S.H.S., OU-Tulsa, Department of Family Medicine; and Ginger Haines, B.S., Janet Gaskins, M.S., C.F.R.E., and staff, OU-Tulsa Department of Family Medicine, Division of Research.

## The Author

DOUGLAS IVINS, M.D., M.S.C.E., is assistant professor in the Department of Family Medicine at the University of Oklahoma College of Medicine-Tulsa. He received his medical degree from the University of Medicine and Dentistry of New Jersey-Robert Wood Johnson Medical School, New Brunswick, and completed a family practice residency at the Memorial Hospital of Burlington County, Mt. Holly, N.J. Dr. Ivins completed a research/medical informatics fellowship at the University of Pennsylvania School of Medicine, Philadelphia, where he also received a master's degree in clinical epidemiology and biostatistics.

Address correspondence to Douglas Ivins, M.D., M.S.C.E., University of Oklahoma College of Medicine-Tulsa, Dept. of Family Medicine, 1111 South St. Louis Ave., Tulsa, OK 74120 (e-mail: douglas-ivins@ouhsc.edu). Reprints are not available from the author.

Author disclosure: Nothing to disclose.

#### REFERENCES

- 1. Beynnon BD, Renstrom PA, Alosa DM, Baumhauer JF, Vacek PM. Ankle ligament injury risk factors: a prospective study of college athletes. J Orthop Res 2001;19:213-20.
- 2. Woods C, Hawkins R, Hulse M, Hodson A. The Football Association Medical Research Programme: an audit of injuries in professional football: an analysis of ankle sprains. Br J Sports Med 2003;37:233-8.

- Bahr R. Can we prevent ankle sprains? In: MacAuley D, Best TM, eds. Evidence-Based Sports Medicine. 14th ed. London, U.K.: BMJ, 2002:470.
- McKay GD, Goldie PA, Payne WR, Oakes BW. Ankle injuries in basketball: injury rate and risk factors. Br J Sports Med 2001;35:103-8.
- 5. Wexler RK. The injured ankle. Am Fam Physician 1998;57:474-80.
- Wolfe MW, Uhl TL, Mattacola CG, McCluskey LC. Management of ankle sprains [Published correction appears in Am Fam Physician 2001;64:386]. Am Fam Physician 2001;63:93-104.
- 7. Garrick JG, Requa RK. The epidemiology of foot and ankle injuries in sports. Clin Sports Med 1988;7:29-36.
- Beynnon BD, Murphy DF, Alosa DM. Predictive factors for lateral ankle sprains: a literature review. J Athl Train 2002;37:376-80.
- Tabrizi P, McIntyre WM, Quesnel MB, Howard AW. Limited dorsiflexion predisposes to injuries of the ankle in children. J Bone Joint Surg Br 2000;82:1103-6.
- Institute for Clinical Systems Improvement. Ankle sprain. Accessed June 8, 2006, at: http://www.icsi. org/knowledge/detail.asp?catID=29&itemID=150.
- van Dijk CN. How evidence based is our clinical examination of the ankle? In: MacAuley D, Best TM, eds. Evidence-Based Sports Medicine. 14th ed. London, U.K.: BMJ, 2002:445-7.
- 12. Kiter E, Bozkurt M. The crossed-leg test for examination of ankle syndesmosis injuries. Foot Ankle Int 2005;26:187-8.
- Bachmann LM, Kolb E, Koller MT, Steurer J, ter Riet G. Accuracy of Ottawa Ankle Rules to exclude fractures of the ankle and mid-foot: systematic review. BMJ 2003;326:417.
- 14. Safran MR, Zachazewski JE, Benedetti RS, Bartolozzi AR III, Mandelbaum R. Lateral ankle sprains: a comprehensive review part 2: treatment and rehabilitation with an emphasis on the athlete. Med Sci Sports Exerc 1999;31(7 suppl):S438-47.
- Foot and ankle. In: Snider RK, ed. Essentials of Musculoskeletal Care. Rosemont, Ill.: American Academy of Orthopaedic Surgeons, 2001:392.
- Thompson C, Kelsberg G, St Anna L, Poddar S. Clinical inquiries. Heat or ice for acute ankle sprain? J Fam Pract 2003;52:642-3.
- Bleakley C, McDonough S, MacAuley D. The use of ice in the treatment of acute soft-tissue injury: a systematic review of randomized controlled trials. Am J Sports Med 2004;32:251-61.
- Wilkerson GB, Horn-Kingery HM. Treatment of the inversion ankle sprain: comparison of different modes of compression and cryotherapy. J Orthop Sports Phys Ther 1993;17:240-6.

- Slatyer MA, Hensley MJ, Lopert R. A randomized controlled trial of piroxicam in the management of acute ankle sprain in Australian Regular Army recruits. The Kapooka Ankle Sprain Study. Am J Sports Med 1997;25:544-53.
- 20. Petrella R, Ekman EF, Schuller R, Fort JG. Efficacy of celecoxib, a COX-2-specific inhibitor, and naproxen in the management of acute ankle sprain: results of a double-blind, randomized controlled trial. Clin J Sport Med 2004;14:225-31.
- Kerkhoffs GM, Rowe BH, Assendelft WJ, Kelly KD, Struijs PA, van Dijk CN. Immobilisation for acute ankle sprain. A systematic review. Arch Orthop Trauma Surg 2001;121:462-71.
- Kerkhoffs GM, Struijs PA, Marti RK, Assendelft WJ, Blankevoort L, van Dijk CN. Different functional treatment strategies for acute lateral ankle ligament injuries in adults. Cochrane Database Syst Rev 2002;(3): CD002938.
- Karlsson J, Eriksson BI, Bergsten T, Rudholm O, Sward L. Comparison of two anatomic reconstructions for chronic lateral instability of the ankle joint. Am J Sports Med 1997;25:48-53.
- 24. Zeegers AC. Supination injury of the ankle joint [Thesis]. Utrecht, the Netherlands: University of Utrecht, 1995.
- 25. Kerkhoffs GM, Handoll HH, de Bie R, Rowe BH, Struijs PA. Surgical versus conservative treatment for acute injuries of the lateral ligament complex of the ankle in adults. Cochrane Database Syst Rev 2002;(3):CD000380.
- 26. Pijnenburg AC, Bogaard K, Krips R, Marti RK, Bossuyt PM, van Dijk CN. Operative and functional treatment of rupture of the lateral ligament of the ankle. A randomised, prospective trail. J Bone Joint Surg Br 2003;85:525-30.
- Van Der Windt DA, Van Der Heijden GJ, Van Den Berg SG, Ter Riet G, De Winter AF, Bouter LM. Ultrasound therapy for acute ankle sprains. Cochrane Database Syst Rev 2002;(1):CD001250.
- Handoll HH, Rowe BH, Quinn KM, de Bie R. Interventions for preventing ankle ligament injuries. Cochrane Database Syst Rev 2001;(3):CD000018.
- Olmsted LC, Vela LI, Denegar CR, Hertel J. Prophylactic ankle taping and bracing: a numbers-needed-to-treat and cost-benefit analysis. J Athl Train 2004;39:95-100.
- Verhagen E, van der Beek A, Twisk J, Bouter L, Bahr R, van Mechelen W. The effect of a proprioceptive balance board training program for the prevention of ankle sprains: a prospective controlled trial. Am J Sports Med 2004;32:1385-93.
- Holme E, Magnusson SP, Becher K, Bieler T, Aagaard P, Kjaer M. The effect of supervised rehabilitation on strength, postural sway, position sense and re-injury risk after acute ankle ligament sprain. Scand J Med Sci Sports 1999;9:104-9.