# Edema: Diagnosis and Management

KATHRYN P. TRAYES, MD, and JAMES S. STUDDIFORD, MD, *Thomas Jefferson University Hospital*, *Philadelphia*, *Pennsylvania* 

SARAH PICKLE, MD, Rutgers Robert Wood Johnson Medical School, New Brunswick, New Jersey AMBER S. TULLY, MD, Cleveland Clinic, Cleveland, Ohio

Edema is an accumulation of fluid in the interstitial space that occurs as the capillary filtration exceeds the limits of lymphatic drainage, producing noticeable clinical signs and symptoms. The rapid development of generalized pitting edema associated with systemic disease requires timely diagnosis and management. The chronic accumulation of edema in one or both lower extremities often indicates venous insufficiency, especially in the presence of dependent edema and hemosiderin deposition. Skin care is crucial in preventing skin breakdown and venous ulcers. Eczematous (stasis)

dermatitis can be managed with emollients and topical steroid creams. Patients who have had deep venous thrombosis should wear compression stockings to prevent postthrombotic syndrome. If clinical suspicion for deep venous thrombosis remains high after negative results are noted on duplex ultrasonography, further investigation may include magnetic resonance venography to rule out pelvic or thigh proximal venous thrombosis or compression. Obstructive sleep apnea may cause bilateral leg edema even in the absence of pulmonary hypertension. Brawny, nonpitting skin with edema characterizes lymphedema, which can present in one or both lower extremities. Possible secondary causes of lymphedema include tumor, trauma, previous pelvic surgery, inguinal lymphadenectomy, and previous radiation therapy. Use of pneumatic compression devices or compression stockings may be helpful in these cases. (*Am Fam Physician*. 2013;88(2):102-110. Copyright © 2013 American Academy of Family Physicians.)

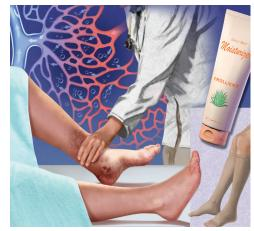

ILLUSTRATION BY CRAIG ZUCKERMAN

▶ Patient information: A handout on this topic is available at http:// familydoctor.org/ familydoctor/en/diseasesconditions/edema.html.



CME This clinical content conforms to AAFP criteria for continuing medical education (CME). See CME Quiz on page 95.

Author disclosure: No relevant financial affiliations.

dema is an accumulation of fluid in the intercellular tissue that results from an abnormal expansion in interstitial fluid volume. The fluid between the interstitial and intravascular spaces is regulated by the capillary hydrostatic pressure gradient and the oncotic pressure gradient across the capillary. The accumulation of fluid occurs when local or systemic conditions disrupt this equilibrium (*Table 1*<sup>1-13</sup>), leading to increased capillary hydrostatic pressure, increased plasma volume, decreased plasma oncotic pressure (hypoalbuminemia), increased capillary permeability, or lymphatic obstruction.

## Assessment of Edema

The history should include the timing of the edema, whether it changes with position, and if it is unilateral or bilateral, as well as

a medication history and an assessment for systemic diseases (*Table 2*). Acute swelling of a limb over a period of less than 72 hours is more characteristic of deep venous thrombosis (DVT), cellulitis, ruptured popliteal cyst, acute compartment syndrome from trauma, or recent initiation of calcium channel blockers (*Figures 1 and 2*). The chronic accumulation of more generalized edema is due to the onset or exacerbation of chronic systemic conditions, such as congestive heart failure (CHF), renal disease, or hepatic disease.<sup>4,5</sup>

Dependent edema caused by venous insufficiency is more likely to improve with elevation and worsen with dependency.<sup>5,14</sup> Edema associated with decreased plasma oncotic pressure (e.g., malabsorption, liver failure, nephrotic syndrome) does not change with dependency.

Unilateral swelling from compression or compromise of venous or lymphatic

drainage can result from DVT, venous insufficiency, venous obstruction by tumor (e.g., tumor obstruction of the iliac vein), lymphatic obstruction (e.g., from a pelvic tumor or lymphoma), or lymphatic destruction (e.g., congenital vs. secondary from a tumor, radiation, or filariasis). Bilateral or generalized swelling suggests

Table 1. Systemic and Localized Causes of Edema

a systemic cause, such as CHF (especially right-sided), pulmonary hypertension, chronic renal or hepatic disease (causing hypoalbuminemia), protein-losing enteropathies, or severe malnutrition.<sup>1,4,5</sup>

Edema can be an adverse effect of certain medications (*Table 3*<sup>1-5</sup>). The mechanism often includes the retention

> of salt and water with increased capillary hydrostatic pressure. Diuretic use may cause volume depletion and reflex stimulation of the renin-angiotensin system.

> The history should also include questions about cardiac, renal, thyroid, or hepatic disease. Graves disease can lead to pretibial myxedema, whereas hypothyroidism can cause generalized myxedema. Although considered a diagnosis of exclusion, obstructive sleep apnea has been shown to cause edema. One study evaluated the apnea-hypopnea index in patients with obstructive sleep apnea and found that even when adjusted for age, body mass index, and the presence of hypertension and diabetes mellitus, the index was higher in patients who had edema.15

#### Mechanism of action Systemic Allergic reaction, urticaria, and Increased capillary permeability angioedema Cardiac disease Increased capillary permeability from systemic venous hypertension; increased plasma volume Hepatic disease Increased capillary permeability from systemic venous hypertension; decreased plasma oncotic pressure from reduced protein synthesis Malabsorption/protein-calorie Reduced protein synthesis leading to malnutrition decreased plasma oncotic pressure Obstructive sleep apnea Pulmonary hypertension resulting in increased capillary hydrostatic pressure Pregnancy and premenstrual edema Increased plasma volume Renal disease Increased plasma volume; decreased plasma oncotic pressure from protein

## Localized

Cellulitis Chronic venous insufficiency

Compartment syndrome

Complex regional pain syndrome type 1 (reflex sympathetic dystrophy) Deep venous thrombosis Iliac vein obstruction

Lipedema

Lymphedema

Primary: congenital lymphedema, lymphedema praecox, lymphedema tarda

Secondary: from axillary lymph node dissection, surgery (e.g., coronary artery bypass graft, inguinal lymphadenectomy), trauma, radiation, tumor, filariasis

May-Thurner syndrome (compression of left iliac vein by right iliac artery)

Increased capillary permeability Increased capillary permeability caused by local venous hypertension Increased capillary permeability caused by local venous hypertension

Neurogenically mediated increased capillary permeability

Increased capillary permeability Increased capillary permeability caused by local venous hypertension

Accumulation of fluid in adipose tissue Lymphatic obstruction

Increased capillary permeability caused by local venous hypertension from compression

Information from references 1 through 13.

### PHYSICAL EXAMINATION

The physical examination should assess for systemic causes of edema, such as heart failure (e.g., jugular venous distention, crackles), renal disease (e.g., proteinuria, oliguria), hepatic disease (e.g., jaundice, ascites, asterixis), or thyroid disease (e.g., exophthalmos, tremor, weight loss). Edema should also be evaluated for pitting, tenderness, and skin changes.

Pitting describes an indentation that remains in the edematous area after pressure is applied (Figure 3). This occurs when fluid in the interstitial space has a low concentration of protein, which is associated with decreased plasma oncotic pressure and disorders caused by increased capillary pressure (e.g., DVT, CHF, iliac vein compression).<sup>4,16</sup> The physician should describe the location, timing, and extent of the pitting to determine treatment response. Lower extremity examination should focus on the medial malleolus, the bony portion of the tibia, and the dorsum of the foot. Pitting edema

Table 2. Diagnosis and Management of Common Causes of Localized Edema

Etiology	Onset and location	Examination findings	Evaluation methods	Treatment
Unilateral predor	minance			
Chronic venous insufficiency	Onset: chronic; begins in middle to older age Location: lower extremities; bilateral distribution in later stages	Soft, pitting edema with reddish-hued skin; predilection for medial ankle/calf Associated findings: venous ulcerations over medial malleolus; weeping erosions	Duplex ultrasonography Ankle-brachial index to evaluate for arterial insufficiency	Compression stockings Pneumatic compression device if stockings are contraindicated Horse chestnut seed extrac Skin care (e.g., emollients, topical steroids)
Complex regional pain syndrome type 1 (reflex sympathetic dystrophy)	Onset: chronic; following trauma or other inciting event Location: upper or lower extremities; contralateral limb at risk regardless of trauma	Soft tissue edema distal to affected limb Associated findings: (early) warm, tender skin with diaphoresis; (late) thin, shiny skin with atrophic changes	History and examination Radiography Three-phase bone scintigraphy Magnetic resonance imaging	Systemic steroids Topical dimethyl sulfoxide solution Physical therapy Tricyclic antidepressants Calcium channel blockers
DVT	Onset: acute	Pitting edema with	D-dimer assay	Anticoagulation therapy
	Location: upper or lower extremities	tenderness, with or without erythema; positive Homans sign	Duplex ultrasonography Magnetic resonance venography to rule out pelvic or thigh DVT (if clinical suspicion is high), or extrinsic venous compression (May-Thurner syndrome in patients with unexplained left-sided DVT) Consider hypercoagulability workup	Compression stockings to prevent postthrombotic syndrome Thrombolysis in select patients
Lymphedema	Onset: chronic; insidious; often following lymphatic obstruction from trauma or surgery Location: upper or lower extremities; bilateral in 30% of patients	Early: dough-like skin; pitting Late: thickened, verrucous, fibrotic, hyperkeratotic skin Associated findings: inability to tent skin over second digit, swelling of dorsum of foot with squared off digits, painless heaviness in extremity	Clinical diagnosis Lymphoscintigraphy T1-weighted magnetic resonance lymphangiography	Complex decongestive physiotherapy Compression stockings with adjuvant pneumatic compression devices Skin care Surgery in limited cases
Bilateral predomi				
Lipedema	Onset: chronic; begins around or after puberty Location: predominantly lower extremities; involves thighs, legs, buttocks; spares feet, ankles, and upper torso	Nonpitting edema; increased distribution of soft, adipose tissue Associated findings: medial thigh and tibial tenderness; fat pad anterior to lateral malleoli	Clinical diagnosis	No effective treatment Weight loss does not improve edema
Medication- induced edema	Onset: weeks after initiation of medication; resolves within days of stopping offending medication  Location: lower extremities	Soft, pitting edema	Clinical history suggesting recent initiation of offending medication	Cessation of medication
Obstructive sleep apnea	Onset: chronic Location: lower extremities	Mild, pitting edema Associated findings: daytime fatigue, snoring, obesity	Suggestive clinical history Polysomnography Echocardiography	Positive pressure ventilation Treatment of pulmonary hypertension if suggested on echocardiography

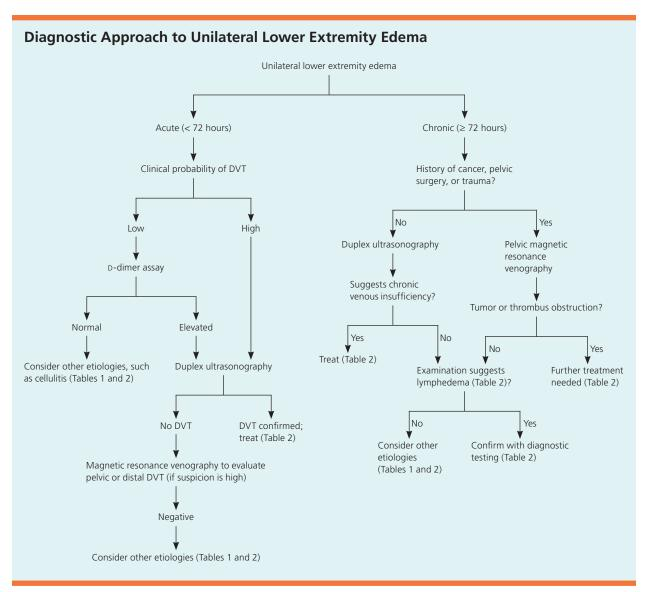

Figure 1. Algorithm for the diagnosis of unilateral lower extremity edema. (DVT = deep venous thrombosis.)

also occurs in the early stages of lymphedema because of an influx of protein-rich fluid into the interstitium, before fibrosis of the subcutaneous tissue; therefore, its presence should not exclude the diagnosis of lymphedema.<sup>6,7</sup> Tenderness to palpation over the edematous area is associated with DVT and complex regional pain syndrome type 1 (i.e., reflex sympathetic dystrophy). Conversely, lymphedema generally does not elicit pain with palpation.

Changes in skin temperature, color, and texture provide clues to the cause of edema. For example, acute DVT and cellulitis (*Figure 4*) may produce increased warmth over the affected area. Because of the deposition of hemosiderin, chronic venous insufficiency is often associated with skin that has a brawny, reddish hue and commonly involves the medial malleolus<sup>4,5,8</sup> (*eFigure A*). As venous insufficiency progresses, it can result in lipodermatosclerosis (*Figure 5*), which is

associated with marked sclerotic and hyperpigmented tissue, and characterized by fibrosis and hemosiderin deposition that can lead to venous ulcers over the medial malleolus. These ulcers may progress to deep, weeping erosions. Myxedema from hypothyroidism presents with a generalized dry, thick skin with nonpitting periorbital edema and yellow to orange skin discoloration over the knees, elbows, palms, and soles. Localized pretibial myxedema may be caused by Graves disease (*eFigure B*). In the late stages of complex regional pain syndrome, the skin may appear shiny with atrophic changes. In the early stages of lymphedema, the skin has a doughy appearance, whereas in the later stages, it becomes fibrotic, thickened, and verrucous (*eFigure C*).

Examination of the feet is important in lower extremity edema. In patients with lymphedema, there is an inability to tent the skin of the dorsum of the second toe using a pincer grasp (Kaposi-Stemmer sign)<sup>7,9-11</sup> (eFigure D).

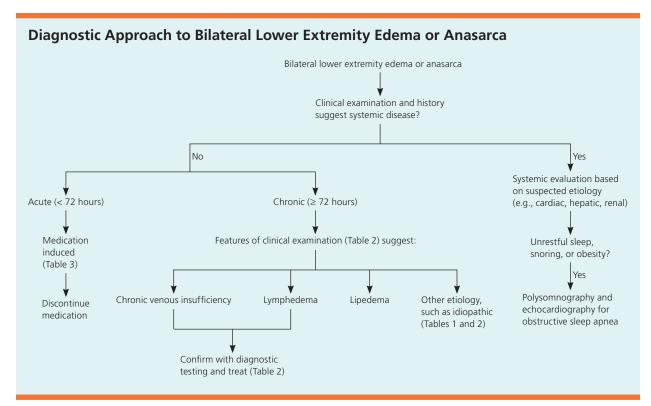

Figure 2. Algorithm for the diagnosis of bilateral lower extremity edema or anasarca.

In patients with lipedema, which is a pathologic accumulation of adipose tissue in the extremities, the feet are generally spared, although the ankles often have prominent malleolar fat pads. <sup>12</sup> Lipedema can also involve the upper extremities.

#### **DIAGNOSTIC TESTING**

Recommendations for diagnostic testing are listed in *Table 2*. The following laboratory tests are useful for diagnosing systemic causes of edema: brain natriuretic peptide measurement (for CHF), creatinine measurement and urinalysis (for renal disease), and hepatic enzyme and albumin measurement (for hepatic disease). In patients who present with acute onset of unilateral upper or lower extremity swelling, a D-dimer enzymelinked immunosorbent assay can rule out DVT in low-risk patients. However, this test has a low specificity, and D-dimer concentrations may be elevated in the absence of thrombosis. <sup>13,17,18</sup>

## **ULTRASONOGRAPHY**

Venous ultrasonography is the imaging modality of choice in the evaluation of suspected DVT. Compression ultrasonography with or without Doppler waveform analysis has a high sensitivity (95%) and specificity (96%) for proximal thrombosis; however, the sensitivity is lower for calf veins (73%). <sup>13,19,20</sup> Duplex ultrasonography can also be used to confirm the diagnosis of chronic venous insufficiency.

## LYMPHOSCINTIGRAPHY

Lymph flow cannot be detected with ultrasonography. Therefore, indirect radionuclide lymphoscintigraphy, which shows absent or delayed filling of lymphatic

Class	Specific medications		
Antidepressants	Monoamine oxidase inhibitors, trazodone		
Antihypertensives	Beta-adrenergic blockers, calcium channel blockers, clonidine (Catapres), hydralazine, methyldopa, minoxidil		
Antivirals	Acyclovir (Zovirax)		
Chemotherapeutics	Cyclophosphamide, cyclosporine (Sandimmune), cytosine arabinoside mithramycin		
Cytokines	Granulocyte colony-stimulating factor, granulocyte-macrophage colony- stimulating factor, interferon alfa, interleukin-2, interleukin-4		
Hormones	Androgen, corticosteroids, estrogen, progesterone, testosterone		
Nonsteroidal anti- inflammatory drugs	Celecoxib (Celebrex), ibuprofen		

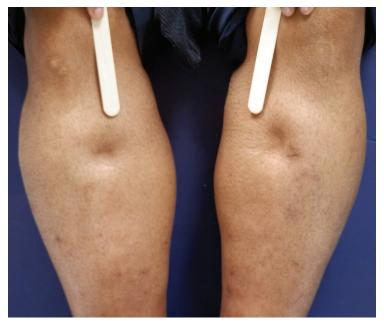

**Figure 3.** Pitting edema, bilateral, as observed in a patient with congestive heart failure.

channels, is the method of choice for evaluating lymphedema when the diagnosis cannot be made clinically.<sup>11,21</sup>

## **MAGNETIC RESONANCE IMAGING**

Patients with unilateral lower extremity edema who do not demonstrate a proximal thrombosis on duplex ultrasonography may require additional imaging to diagnose the cause of edema if clinical suspicion for DVT remains high. Magnetic resonance angiography with venography of the lower extremity and pelvis can be used to evaluate for intrinsic or extrinsic pelvic or thigh DVT. 22,23 Compression of the left iliac vein by the right iliac artery (May-Thurner syndrome) should be suspected in women between 18 and 30 years of age who present with edema of the left lower extremity.<sup>24,25</sup> Magnetic resonance imaging may aid in the diagnosis of musculoskeletal etiologies, such as a gastrocnemius tear or popliteal cyst. T1-weighted magnetic resonance lymphangiography can be used to directly visualize the lymphatic channels when lymphedema is suspected.<sup>7,11,26</sup>

## **OTHER STUDIES**

Echocardiography to evaluate pulmonary arterial pressures is recommended for patients with obstructive sleep apnea and edema.<sup>27,28</sup> In one study of patients with obstructive sleep apnea, 93% of those with edema had elevated right arterial pressures.<sup>27</sup> Pulmonary hypertension has long been thought to be the cause of edema

associated with obstructive sleep apnea. However, one study found that although a high proportion of patients with edema had obstructive sleep apnea (more than two-thirds), nearly one-third of these patients did not have pulmonary hypertension, which suggests a stronger correlation between edema and obstructive sleep apnea than can be explained by the presence of pulmonary hypertension alone.<sup>28</sup>

## **Management of Edema**

Management of edema should be guided by the underlying etiology, which commonly includes chronic venous insufficiency, lymphedema, DVT, and medication-induced edema, among others (*Table 2*).

#### CHRONIC VENOUS INSUFFICIENCY

In patients with chronic venous insufficiency, diuretic therapy should be avoided unless a comorbid condition requires it (e.g., CHF). Mechanical therapies, including leg

elevation and compression stockings with 20 to 30 mm Hg for mild edema and 30 to 40 mm Hg for severe edema complicated by ulceration, are recommended.<sup>1,4,5,8,29</sup> Compression therapy is contraindicated in patients with peripheral arterial disease. A study of 120 patients with

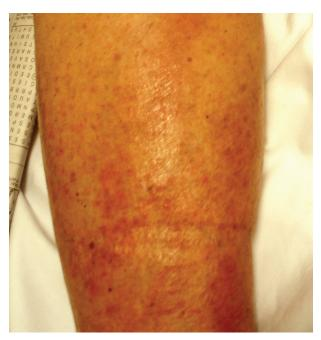

**Figure 4.** Acute deep venous thrombosis with overlying cellulitis.

venous ulcers showed that 6% had mixed arterial-venous ulcers.<sup>30</sup> In another study, a higher prevalence of peripheral arterial disease was found in women with symptoms of chronic venous insufficiency vs. those without symptoms.<sup>31</sup> Thus, measurement of ankle-brachial index should be considered in patients with risk factors for peripheral arterial disease before prescribing compression therapy.

Mixed evidence exists for the use of pneumatic compression devices in patients with chronic venous insufficiency.<sup>29,32</sup> However, these devices should be considered for patients in whom compression stockings are contraindicated. For mild to moderate chronic venous insufficiency, oral horse chestnut seed extract may be an alternative or adjunctive treatment to compression therapy.<sup>33,34</sup>

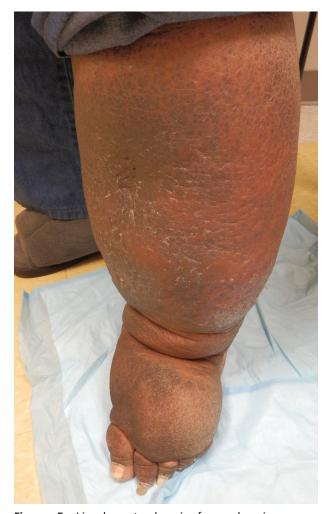

**Figure 5.** Lipodermatosclerosis from chronic venous insufficiency associated with marked sclerotic and hyperpigmented tissue.

Local skin and wound care of venous ulcers is essential in preventing secondary cellulitis and dermatitis. Eczematous (stasis) dermatitis, characterized by dry, inflamed, scaling skin overlying superficial varicose veins, often occurs in patients with chronic venous insufficiency.<sup>35</sup> Treatment includes daily hydration with emollients and short courses of topical steroid creams for severely inflamed skin.<sup>36</sup>

#### LYMPHEDEMA

The mainstay of lymphedema treatment involves complex decongestive physiotherapy, which is composed of manual lymphatic massage and multilayer bandages. The initial goal is to improve fluid resorption until a maximum therapeutic response is reached. The maintenance phase of treatment includes compression stockings at 30 to 40 mm Hg.<sup>11,37,38</sup> Pneumatic compression devices have been shown to augment standard therapies. One randomized controlled trial of women with breast cancerrelated lymphedema showed statistically significant improvement in lymphatic function following one hour of pneumatic compression therapy.<sup>39</sup> In a study of 155 patients with cancer- and non-cancer-related lymphedema, 95% of patients noted reduction in limb edema after using pneumatic compression devices at home.<sup>40</sup> Surgical debulking or bypass procedures are limited to severe refractory cases.7 Diuretics do not have a role in the treatment of lymphedema.

## **DEEP VENOUS THROMBOSIS**

Acute thrombotic events are treated with anticoagulation therapy (unfractionated or low-molecular-weight heparin or warfarin [Coumadin]) to prevent progression of a clot or the development of postthrombotic syndrome.<sup>13</sup> Postthrombotic syndrome is characterized by chronic leg swelling, pain, cramping, and skin changes including telangiectasias, which occur in 20% to 50% of patients within five years of a thrombotic event. 41-43 In addition to anticoagulation, compression stockings should be used after a DVT to prevent postthrombotic syndrome. In a Cochrane review of two randomized controlled trials comparing elastic compression stockings (20 to 30 mm Hg) with placebo in patients with DVT, those who wore compression stockings had a statistically significant reduction in the risk of developing postthrombotic syndrome (odds ratio = 0.39; 95% confidence interval, 0.20 to 0.76) after two years.<sup>41</sup> A randomized controlled trial of 209 patients with proximal DVT showed that those who received catheter-directed thrombolysis in addition to conservative therapy with compression stockings and anticoagulation had a lower prevalence

Clinical recommendation	Evidence rating	References
Magnetic resonance venography of the lower extremity and pelvis should be obtained in patients with unilateral left leg swelling and negative results on duplex ultrasonography if there is high clinical suspicion for deep venous thrombosis.	С	22, 23
Echocardiography should be performed in patients with obesity, obstructive sleep apnea, and edema to evaluate pulmonary arterial pressures.	С	27, 28
Ankle-brachial index should be measured in patients with chronic venous insufficiency and cardiovascular risk factors before initiation of compression therapy, which is contraindicated in peripheral arterial disease.	C	30, 31
Daily hydration with emollients and short courses of topical steroid creams for severely inflamed skin should be used to treat eczematous (stasis) dermatitis associated with chronic venous insufficiency.	С	36
Pneumatic compression devices should be used in conjunction with standard therapy in patients with lymphedema.	С	11, 39, 40
Compression stockings should be used in patients following deep venous thrombosis to prevent postthrombotic syndrome.	А	41-43

A = consistent, good-quality patient-oriented evidence; B = inconsistent or limited-quality patient-oriented evidence; C = consensus, disease-oriented evidence, usual practice, expert opinion, or case series. For information about the SORT evidence rating system, go to http://www.aafp.org/afpsort.

of postthrombotic syndrome after 24 months compared with conservative therapy alone, suggesting that thrombolysis may be a treatment option for select patients.<sup>44</sup>

#### MEDICATION-INDUCED EDEMA

In patients with suspected medication-induced edema, the offending medication should be discontinued if possible. In patients taking calcium channel blockers to treat hypertension, use of an angiotensin-converting enzyme inhibitor may be more beneficial than angiotensin receptor blocker therapy in reducing calcium channel blocker-induced peripheral edema. 45,46

#### **OTHER CAUSES**

There is no treatment for lipedema. Weight loss does not affect this condition. Complex regional pain syndrome is treated with physical therapy in combination with medications such as systemic steroids and tricyclic antidepressants.<sup>47</sup> Obstructive sleep apnea is treated with positive pressure ventilation.<sup>48</sup>

Data Sources: A PubMed search was performed for clinical reviews, randomized controlled trials, and meta-analyses. Key search terms were edema, oedema, peripheral edema, lower extremity edema, venous insufficiency, deep vein thrombosis, lymphedema, obstructive sleep apnea, and iliac vein syndrome. Also reviewed were the Cochrane database, National Guideline Clearinghouse, Essential Evidence Plus, UpToDate, and the U.S. Preventive Services Task Force website. Search date: January 2012.

#### The Authors

KATHRYN P. TRAYES, MD, is an assistant professor in the Department of Family and Community Medicine at Thomas Jefferson University Hospital in Philadelphia, Pa.

JAMES S. STUDDIFORD, MD, is a professor in the Department of Family and Community Medicine at Thomas Jefferson University Hospital.

SARAH PICKLE, MD, is an instructor in the Department of Family Medicine and Community Health at Rutgers Robert Wood Johnson Medical School

in New Brunswick, N.J. At the time the article was written, Dr. Pickle was a resident in the Department of Family Medicine and Community Health at the University of Medicine and Dentistry of New Jersey's Robert Wood Johnson Medical School.

AMBER S. TULLY, MD, is an assistant professor in the Department of Family Medicine at the Cleveland Clinic in Cleveland, Ohio.

Address correspondence to Kathryn P. Trayes, MD, Thomas Jefferson University, 1020 Locust St., Ste. 157, Philadelphia, PA 19107 (e-mail: Kathryn.trayes@jefferson.edu). Reprints are not available from the authors.

#### **REFERENCES**

- Braunwald E, Loscalzo J. Edema. In: Longo DL, Fauci AS, Kasper DL, Hauser SL, Jameson JL, Loscalzo J, eds. Harrison's Principles of Internal Medicine. 18th ed. New York, NY: McGraw-Hill; 2011. http://www. accessmedicine.com/content.aspx?aid=9097476. Accessed January 7, 2012
- O'Brien JG, Chennubhotla SA, Chennubhotla RV. Treatment of edema. Am Fam Physician. 2005;71(11):2111-2117.
- 3. Cho S, Atwood JE. Peripheral edema. *Am J Med*. 2002;113(7):580-586.
- 4. Yale SH, Mazza JJ. Approach to diagnosing lower extremity edema. *Compr Ther.* 2001;27(3):242-252.
- Ely JW, Osheroff JA, Chambliss ML, Ebell MH. Approach to leg edema of unclear etiology. J Am Board Fam Med. 2006;19(2):148-160.
- Warren AG, Brorson H, Borud LJ, Slavin SA. Lymphedema: a comprehensive review. Ann Plast Surg. 2007;59(4):464-472.
- Tiwari A, Cheng KS, Button M, Myint F, Hamilton G. Differential diagnosis, investigation, and current treatment of lower limb lymphedema. Arch Surg. 2003;138(2):152-161.
- 8. Alguire PC, Mathes BM. Chronic venous insufficiency and venous ulceration. *J Gen Intern Med.* 1997;12(6):374-383.
- 9. Rockson SG. Lymphedema. Am J Med. 2001;110(4):288-295.
- 10. Rockson SG. Diagnosis and management of lymphatic vascular disease. J Am Coll Cardiol. 2008;52(10):799-806.
- Rockson SG. Current concepts and future directions in the diagnosis and management of lymphatic vascular disease. Vasc Med. 2010; 15(3):223-231.
- Rudkin GH, Miller TA. Lipedema: a clinical entity distinct from lymphedema. Plast Reconstr Surg. 1994;94(6):841-847.
- 13. Kesieme E, Kesieme C, Jebbin N, Irekpita E, Dongo A. Deep vein thrombosis: a clinical review. *J Blood Med*. 2011;2:59-69.

#### Edema

- Topham EJ, Mortimer PS. Chronic lower limb oedema. Clin Med. 2002;2(1):28-31.
- Iftikhar I, Ahmed M, Tarr S, Zyzanski SJ, Blankfield RP. Comparison of obstructive sleep apnea patients with and without leg edema. Sleep Med. 2008;9(8):890-893.
- Villeco JP. Edema: a silent but important factor. J Hand Ther. 2012;25(2):153-162.
- Gorman WP, Davis KR, Donnelly R. ABC of arterial and venous disease.
   Swollen lower limb-1: general assessment and deep vein thrombosis [published correction appears in *BMJ*. 2000;321(7256):266]. *BMJ*. 2000;320(7247):1453-1456.
- Brotman DJ, Segal JB, Jani JT, Petty BG, Kickler TS. Limitations of p-dimer testing in unselected inpatients with suspected venous thromboembolism. Am J Med. 2003;114(4):276-282.
- Rose SC, Zwiebel WJ, Nelson BD, et al. Symptomatic lower extremity deep venous thrombosis: accuracy, limitations, and role of color duplex flow imaging in diagnosis [published correction appears in *Radiology*. 1990;176(3):879]. *Radiology*. 1990;175(3):639-644.
- Kearon C, Julian JA, Newman TE, Ginsberg JS. Noninvasive diagnosis of deep venous thrombosis. McMaster Diagnostic Imaging Practice Guidelines Initiative [published correction appears in *Ann Intern Med.* 1998;129(5):425]. *Ann Intern Med.* 1998;128(8):663-677.
- Studdiford J, Lamb K, Stonehouse A. Evaluating edema of the hands. J Musculoskel Med. 2009;26(1):30-36.
- Wolpert LM, Rahmani O, Stein B, Gallagher JJ, Drezner AD. Magnetic resonance venography in the diagnosis and management of May-Thurner syndrome. Vasc Endovascular Surg. 2002;36(1):51-57.
- American College of Radiology. ACR Appropriateness Criteria: suspected lower extremity deep vein thrombosis. http://gm.acr.org/ SecondaryMainMenuCategories/quality\_safety/app\_criteria/pdf/ Vascular/SuspectedLowerExtremityDeepVeinThrombosisDoc19.aspx. Accessed January 30, 2012.
- Umeoka S, Koyama T, Togashi K, Kobayashi H, Akuta K. Vascular dilatation in the pelvis: identification with CT and MR imaging. *Radiographics*. 2004;24(1):193-208.
- 25. Naik A, Mian T, Abraham A, Rajput V. Iliac vein compression syndrome: an underdiagnosed cause of lower extremity deep venous thrombosis. *J Hosp Med.* 2010;5(7):E12-E13.
- Lawenda BD, Mondry TE, Johnstone PA. Lymphedema: a primer on the identification and management of a chronic condition in oncologic treatment. CA Cancer J Clin. 2009;59(1):8-24.
- 27. O'Hearn DJ, Gold AR, Gold MS, Diggs P, Scharf SM. Lower extremity edema and pulmonary hypertension in morbidly obese patients with obstructive sleep apnea. *Sleep Breath*. 2009;13(1):25-34.
- Blankfield RP, Zyzanski SJ. Bilateral leg edema, pulmonary hypertension, and obstructive sleep apnea: a cross-sectional study. J Fam Pract. 2002;51(6):561-564.
- 29. Berliner E, Ozbilgin B, Zarin DA. A systematic review of pneumatic compression for treatment of chronic venous insufficiency and venous ulcers. *J Vasc Surg*. 2003;37(3):539-544.
- Abbade LP, Lastória S, de Almeida Rollo H, Stolf HO. A sociodemographic, clinical study of patients with venous ulcer. *Int J Dermatol*. 2005;44(12):989-992.

- Auzky O, Lanska V, Pitha J, Roztocil K. Association between symptoms of chronic venous disease in the lower extremities and cardiovascular risk factors in middle-aged women. *Int Angiol.* 2011;30(4):335-341.
- Nelson EA, Mani R, Thomas K, Vowden K. Intermittent pneumatic compression for treating venous leg ulcers. Cochrane Database Syst Rev. 2011;(2):CD001899.
- 33. Pittler MH, Ernst E. Horse chestnut seed extract for chronic venous insufficiency. *Cochrane Database Syst Rev.* 2012;(11):CD003230.
- Diehm C, Trampisch HJ, Lange S, Schmidt C. Comparison of leg compression stocking and oral horse-chestnut seed extract therapy in patients with chronic venous insufficiency. *Lancet.* 1996;347(8997):292-294.
- Fitzpatrick TB, Wolf K, Johnson RA, Suurmond R, eds. Chronic venous insufficiency. In: Fitzpatrick's Color Atlas & Synopsis of Clinical Dermatology. 5th ed. New York, NY: McGraw-Hill; 2005:475-479.
- Fitzpatrick TB, Wolf K, Johnson RA, Suurmond R, eds. Atopic dermatitis. In: Fitzpatrick's Color Atlas & Synopsis of Clinical Dermatology. 5th ed. New York, NY: McGraw-Hill; 2005:33-38.
- Stanisic MG, Gabriel M, Pawlaczyk K. Intensive decongestive treatment restores ability to work in patients with advanced forms of primary and secondary lower extremity lymphoedema. *Phlebology.* 2012; 27(7):347-351.
- Badger C, Preston N, Seers K, Mortimer P. Physical therapies for reducing and controlling lymphoedema of the limbs. Cochrane Database Syst Rev. 2004;(4):CD003141.
- Adams KE, Rasmussen JC, Darne C, et al. Direct evidence of lymphatic function improvement after advanced pneumatic compression device treatment of lymphedema. *Biomed Opt Express*. 2010;1(1):114-125.
- Ridner SH, McMahon E, Dietrich MS, Hoy S. Home-based lymphedema treatment in patients with cancer-related lymphedema or noncancerrelated lymphedema. Oncol Nurs Forum. 2008;35(4):671-680.
- Kolbach DN, Sandbrink MW, Hamulyak K, Neumann HA, Prins MH. Non-pharmaceutical measures for prevention of post-thrombotic syndrome. Cochrane Database Syst Rev. 2004;(1):CD004174.
- 42. Kahn SR. Post-thrombotic syndrome after deep venous thrombosis: risk factors, prevention, and therapeutic options. *Clin Adv Hematol Oncol.* 2009;7(7):433-435.
- 43. Prandoni P, Kahn SR. Post-thrombotic syndrome: prevalence, prognostication and need for progress. *Br J Haematol.* 2009;145(3):286-295.
- 44. Enden T, Haig Y, Kløw NE, et al. Long-term outcome after additional catheter-directed thrombolysis versus standard treatment for acute iliofemoral deep vein thrombosis (the CaVenT study): a randomised controlled trial. *Lancet*. 2012;379(9810):31-38.
- 45. Makani H, Bangalore S, Romero J, Wever-Pinzon O, Messerli FH. Effect of renin-angiotensin system blockade on calcium channel blocker-associated peripheral edema. *Am J Med*. 2011;124(2):128-135.
- 46. Makani H, Bangalore S, Romero J, et al. Peripheral edema associated with calcium channel blockers: incidence and withdrawal rate—a meta-analysis of randomized trials. *J Hypertens*. 2011;29(7):1270-1280.
- 47. Birklein F. Complex regional pain syndrome. *J Neurol.* 2005;252(2): 131-138.
- Blankfield RP, Ahmed M, Zyzanski SJ. Effect of nasal continuous positive airway pressure on edema in patients with obstructive sleep apnea. Sleep Med. 2004;5(6):589-592.

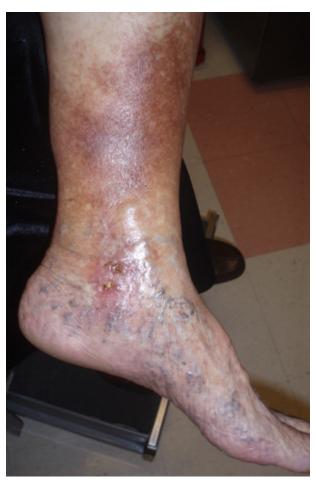

**eFigure A.** Venous insufficiency with venous stasis ulcer over the medial malleolus. Note the yellow-brown hemosiderin deposition.

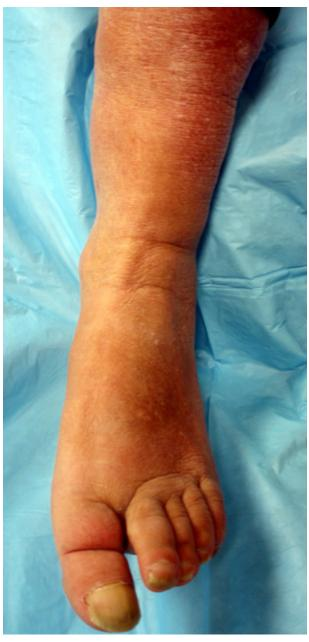

**eFigure B.** Pretibial myxedema causing a peau d'orange appearance in a patient with Graves disease.

## **Edema**

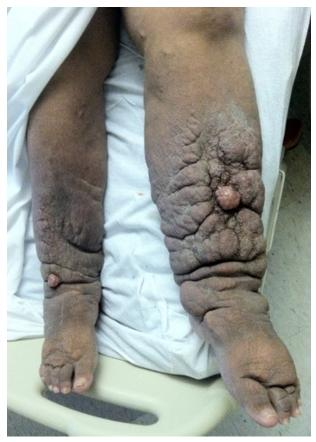

**eFigure C.** Long-standing lymphedema with thickened, verrucous skin.

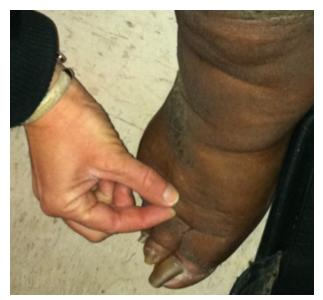

**eFigure D.** Failure to tent the skin overlying the dorsum of the second toe using a pincer grasp (Kaposi-Stemmer sign) in a patient with lymphedema.