Unexplained Lymphadenopathy: Evaluation and Differential Diagnosis

HEIDI L. GADDEY, MD, and ANGELA M. RIEGEL, DO, *Ehrling Bergquist Family Medicine Residency Program,* Offutt Air Force Base, Nebraska

Lymphadenopathy is benign and self-limited in most patients. Etiologies include malignancy, infection, and autoimmune disorders, as well as medications and iatrogenic causes. The history and physical examination alone usually identify the cause of lymphadenopathy. When the cause is unknown, lymphadenopathy should be classified as localized or generalized. Patients with localized lymphadenopathy should be evaluated for etiologies typically associated with the region involved according to lymphatic drainage patterns. Generalized lymphadenopathy, defined as two or more involved regions, often indicates underlying systemic disease. Risk factors for malignancy include age older than 40 years, male sex, white race, supraclavicular location of the nodes, and presence of systemic symptoms such as fever, night sweats, and unexplained weight loss. Palpable supraclavicular, popliteal, and iliac nodes are abnormal, as are epitrochlear nodes greater than 5 mm in diameter. The workup may include blood tests, imaging, and biopsy depending on clinical presentation, location of the lymphadenopathy, and underlying risk factors. Biopsy options include fine-needle aspiration, core needle biopsy, or open excisional biopsy. Antibiotics may be used to treat acute unilateral cervical lymphadenitis, especially in children with systemic symptoms. Corticosteroids have limited usefulness in the management of unexplained lymphadenopathy and should not be used without an appropriate diagnosis. (*Am Fam Physician.* 2016;94(11):896-903. Copyright © 2016 American Academy of Family Physicians.)

CME This clinical content conforms to AAFP criteria for continuing medical education (CME). See CME Quiz Questions on page 868.

Author disclosure: No relevant financial affiliations.

ymphadenopathy refers to lymph nodes that are abnormal in size (e.g., greater than 1 cm) or consistency. Palpable supraclavicular, popliteal, and iliac nodes, and epitrochlear nodes greater than 5 mm, are considered abnormal. Hard or matted lymph nodes may suggest malignancy or infection. In primary care practice, the annual incidence of unexplained lymphadenopathy is 0.6%.1 Only 1.1% of these cases are related to malignancy, but this percentage increases with advancing age.1 Cancers are identified in 4% of patients 40 years and older who present with unexplained lymphadenopathy vs. 0.4% of those younger than 40 years.1 Etiologies of lymphadenopathy can be remembered with the MIAMI mnemonic: malignancies, infections, autoimmune disorders, miscellaneous and unusual conditions, and iatrogenic causes (Table 1).^{2,3} In most cases, the history and physical examination alone identify the cause.

History

Factors that can assist in identifying the etiology of lymphadenopathy include patient age, duration of lymphadenopathy, exposures, associated symptoms, and location (localized vs. generalized). *Table 2* lists common historical clues and their associated diagnoses.² Other historical questions include asking about time course of enlargement, tenderness to palpation, recent infections, recent immunizations, and medications.⁴

AGE AND DURATION

About one-half of otherwise healthy children have palpable lymph nodes at any one time.⁴ Most lymphadenopathy in children is benign or infectious in etiology. In adults and children, lymphadenopathy lasting less than two weeks or greater than 12 months without change in size has a low likelihood of being neoplastic.^{2,5} Exceptions include low-grade Hodgkin lymphomas and indolent non-Hodgkin lymphoma, although both typically have associated systemic symptoms.⁶

EXPOSURES

Environmental, travel-related, animal, and insect exposures should be ascertained. Chronic medication use, infectious exposures, immunization status, and recent immunizations should be reviewed as well.

Clinical recommendation	Evidence rating	References
Jltrasonography should be used as the initial imaging modality for children up to 14 years presenting with a neck mass with or without fever.	С	15
Computed tomography should be used as the initial imaging modality for children older than 14 years and adults presenting with solitary or multiple neck masses.	С	15
n children with acute unilateral anterior cervical lymphadenitis and systemic symptoms, empiric antibiotics that target <i>Staphylococcus aureus</i> and group A streptococci may be given.	С	17
Corticosteroids should be avoided until a definitive diagnosis of lymphadenopathy is made because they could potentially mask or delay histologic diagnosis of leukemia or lymphoma.	С	4
ine-needle aspiration may be used to differentiate malignant from reactive lymphadenopathy.	С	19-22

A = consistent, good-quality patient-oriented evidence; B = inconsistent or limited-quality patient-oriented evidence; C = consensus, disease-oriented evidence, usual practice, expert opinion, or case series. For information about the SORT evidence rating system, go to http://www.aafp.org/afpsort.

Table 3 lists medications commonly associated with lymphadenopathy.² Tobacco and alcohol use and ultraviolet radiation exposure increase concerns for neoplasm. An occupational history that includes mining, masonry, and metal work may elicit workrelated etiologies of lymphadenopathy, such as silicon or beryllium exposure. Asking about sexual history to assess exposure to genital sores or participation in oral intercourse is important, especially for inguinal and cervical lymphadenopathy. Finally, family history may identify familial causes of lymphadenopathy, such as Li-Fraumeni syndrome or lipid storage diseases.²

ASSOCIATED SYMPTOMS

A thorough review of systems aids in identifying any red flag symptoms. Arthralgias, muscle weakness, and rash suggest an autoimmune etiology. Constitutional symptoms of fever, chills, fatigue, and malaise indicate an infectious etiology. In addition to fever, drenching night sweats and unexplained weight loss of greater than 10% of body weight may suggest Hodgkin lymphoma or non-Hodgkin lymphoma.^{2,3,6}

Physical Examination

Overall state of health and height and weight measurements may help identify signs of chronic disease, especially in children.⁷ A complete lymphatic examination should be performed to rule out generalized lymphadenopathy, followed by a focused lymphatic examination with consideration of lymphatic drainage patterns. *Figures 1 through 3* demonstrate typical lymphatic

drainage patterns, as well as common etiologies of lymphadenopathy in these regions.² A skin examination should be performed to rule out other lesions that would point to malignancy and to evaluate for erythematous lines along nodal tracts or any trauma that could lead to an infectious source of the lymphadenopathy. Finally, abdominal examination focused on splenomegaly, although rarely associated with lymphadenopathy, may be useful for detecting

Table 1. MIAMI Mnemonic for Differential Diagnosisof Lymphadenopathy

Malignancies

Kaposi sarcoma, leukemias, lymphomas, metastases, skin neoplasms **Infections**

- Bacterial: brucellosis, cat-scratch disease (*Bartonella*), chancroid, cutaneous infections (staphylococcal or streptococcal), lymphogranuloma venereum, primary and secondary syphilis, tuberculosis, tularemia, typhoid fever
- Granulomatous: berylliosis, coccidioidomycosis, cryptococcosis, histoplasmosis, silicosis
- Viral: adenovirus, cytomegalovirus, hepatitis, herpes zoster, human immunodeficiency virus, infectious mononucleosis (Epstein-Barr virus), rubella
- Other: fungal, helminthic, Lyme disease, rickettsial, scrub typhus, toxoplasmosis

Autoimmune disorders

Dermatomyositis, rheumatoid arthritis, Sjögren syndrome, Still disease, systemic lupus erythematosus

Miscellaneous/unusual conditions

Angiofollicular lymph node hyperplasia (Castleman disease), histiocytosis, Kawasaki disease, Kikuchi lymphadenitis, Kimura disease, sarcoidosis

latrogenic causes

Medications, serum sickness

Information from references 2 and 3.

infectious mononucleosis, lymphocytic leukemias, lymphoma, or sarcoidosis.^{2,5}

NODAL CHARACTER AND SIZE

The quality and size of lymph nodes should be assessed. Lymph node qualities include warmth, overlying erythema, tenderness, mobility, fluctuance, and consistency. Shotty lymphadenopathy is the presence of multiple small lymph nodes that feel like "buck shots" under the skin.⁸ This usually implies reactive lymphadenopathy from viral infection. A painless, hard, irregular mass or a firm, rubbery lesion that is immobile or fixed may represent a malignancy, although in general, qualitative characteristics are unable to reliably predict malignancy. Painful or tender lymphadenopathy is nonspecific and may represent possible inflammation caused by infection, but it can also be the result of hemorrhage into a node or necrosis.³ No specific nodal size is indicative of malignancy.³

Localized Lymphadenopathy HEAD AND CERVICAL

Head and neck lymphadenopathy can be classified as submental, submandibular, anterior or posterior cervical, preauricular, and supraclavicular.⁹ Infection is a common cause of head and cervical lymphadenopathy.

	-	
Historical clues	Suggested diagnoses	Initial testing
Fever, night sweats, weight loss, or node located in supraclavicular, popliteal, or iliac region, bruising, splenomegaly	Leukemia, lymphoma, solid tumor metastasis	CBC, nodal biopsy or bone marrow biopsy; imaging with ultrasonography or computed tomography may be considered but should not delay referral for biopsy
Fever, chills, malaise, sore throat, nausea, vomiting, diarrhea; no other red flag symptoms	Bacterial or viral pharyngitis, hepatitis, influenza, mononucleosis, tuberculosis (if exposed), rubella	Limited illnesses may not require any additional testing; depending on clinical assessment, consider CBC, monospot test, liver function tests, cultures, and disease-specific serologies as needed
High-risk sexual behavior	Chancroid, HIV infection, lymphogranuloma venereum, syphilis	HIV-1/HIV-2 immunoassay, rapid plasma reagin, culture of lesions, nucleic acid amplification for chlamydia, migration inhibitory factor test
Animal or food contact		
Cats	Cat-scratch disease (<i>Bartonella</i>) Toxoplasmosis	Serology and polymerase chain reaction Serology
Rabbits, or sheep or cattle wool, hair, or hides	Anthrax Brucellosis Tularemia	Per CDC guidelines Serology and polymerase chain reaction Blood culture and serology
Undercooked meat	Anthrax Brucellosis Toxoplasmosis	Per CDC guidelines Serology and polymerase chain reaction Serology
Recent travel, insect bites	Diagnoses based on endemic region	Serology and testing as indicated by suspected exposure
Arthralgias, rash, joint stiffness, fever, chills, muscle weakness	Rheumatoid arthritis, Sjögren syndrome, dermatomyositis, systemic lupus erythematosus	Antinuclear antibody, anti-doubled-stranded DNA, erythrocyte sedimentation rate, CBC, rheumatoid factor, creatine kinase, electromyography, or muscle biopsy as indicated

Table 2. Clues and Initial Testing to Determine the Cause of Lymphadenopathy

CBC = complete blood count; CDC = Centers for Disease Control and Prevention; HIV = human immunodeficiency virus. Information from reference 2. In children, acute and self-limiting viral illnesses are the most common etiologies of lymphadenopathy.² Inflamed cervical nodes that progress quickly to fluctuation are typically caused by staphylococcal and streptococcal infections and require antibiotic therapy with occasional incision and drainage. Persistent lymphadenopathy lasting several months can be caused by atypical mycobacteria, cat-scratch disease, Kikuchi lymphadenitis, sarcoidosis, and Kawasaki disease, and often can be mistaken for neoplasms.^{2,7} Supraclavicular adenopathy in adults and children is associated with high risk of intra-abdominal malignancy and must be evaluated promptly. Studies found that 34% to 50% of these patients had malignancy, with patients older than 40 years at highest risk.9,10

AXILLARY

Infections or injuries of the upper extremities are a common cause of axillary lymphadenopathy. Common infectious etiologies

Table 3. Medications That Can Cause Lymphadenopathy

Allopurinol	Phenytoin (Dilantin)
Atenolol	Primidone (Mysoline)
Captopril	Pyrimethamine (Daraprim)
Carbamazepine (Tegretol)	Quinidine
Gold	Trimethoprim/sulfamethoxazole
Hydralazine	Sulindac
Penicillins	
	1

Adapted with permission from Bazemore AW, Smucker DR. Lymphadenopathy and malignancy. Am Fam Physician. 2002;66(11):2108.

are cat-scratch disease, tularemia, and sporotrichosis due to inoculation and lymphatic drainage. Absence of an infectious source or traumatic lesions is highly suspicious for a malignant etiology such as Hodgkin lymphoma or non-Hodgkin lymphoma. Breast, lung, thyroid, stomach, colorectal, pancreatic, ovarian, kidney, and skin cancers (malignant melanoma) can metastasize to the axilla.^{3,5} Silicone breast implants

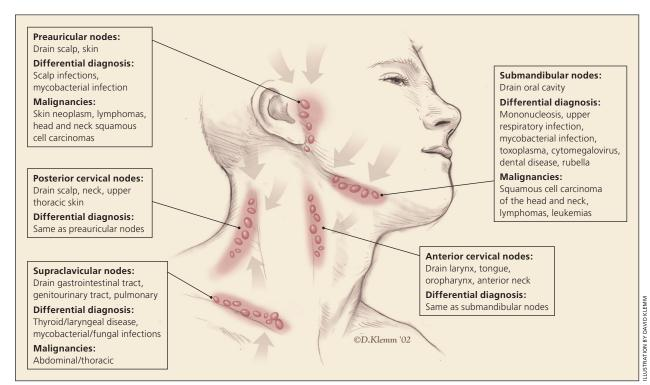

Figure 1. Lymph nodes of the head and neck and the regions that they drain.

Reprinted with permission from Bazemore AW, Smucker DR. Lymphadenopathy and malignancy. Am Fam Physician. 2002;66(11):2106.

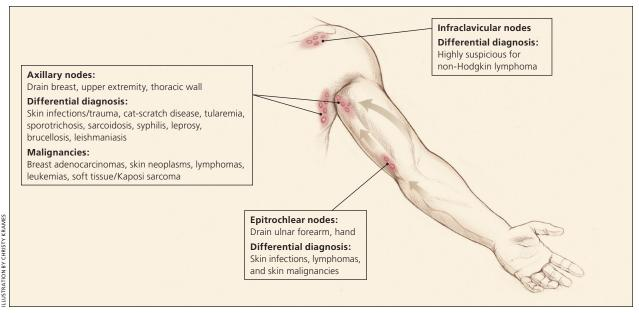

Figure 2. Axillary lymphatics and the structures that they drain.

Reprinted with permission from Bazemore AW, Smucker DR. Lymphadenopathy and malignancy. Am Fam Physician. 2002;66(11):2107.

may also cause axillary lymphadenopathy because of an inflammatory reaction to silicone particles from implant leakage.¹¹

EPITROCHLEAR

Epitrochlear lymphadenopathy (nodes greater than 5 mm) is pathologic and usually suggestive of lymphoma or melanoma.^{2,3} Other causes include infections of the upper extremity, sarcoidosis, and secondary syphilis.

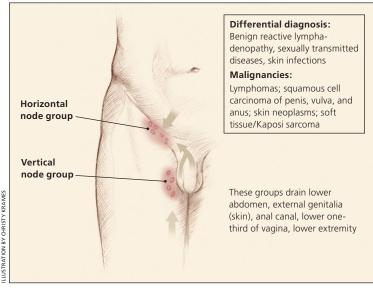

Figure 3. Inguinal lymphatics and the structures that they drain.

Reprinted with permission from Bazemore AW, Smucker DR. Lymphadenopathy and malignancy. Am Fam Physician. 2002;66(11):2107.

INGUINAL

Inguinal lymphadenopathy, with nodes up to 2 cm in diameter, is present in many healthy adults. It is more common in those who walk outdoors barefoot, especially in tropical regions.^{3,12} Common etiologies include sexually transmitted infections such as herpes simplex, lymphogranuloma venereum, chancroid, and syphilis, and lower extremity skin infections. Lymphomas, both Hodgkin and non-Hodgkin, typically do not present in the inguinal region.13 Other inguinal lymphadenopathy-associated malignancies are penile and vulvar squamous cell carcinomas and melanoma. Inguinal lymphadenopathy is present in about one-half of penile or urethral carcinomas.14

Generalized Lymphadenopathy

Generalized lymphadenopathy is the enlargement of more than two noncontiguous lymph node groups.⁸ Significant systemic disease from infections, autoimmune diseases, or disseminated malignancy often causes generalized lymphadenopathy, and specific testing is necessary to determine the diagnosis. Benign causes of generalized lymphadenopathy are self-limited viral illnesses, such as infectious mononucleosis, and medications. Other causes include acute human immunodeficiency virus infection, activated mycobacterial infection, cryptococcosis, cytomegalovirus, Kaposi sarcoma,

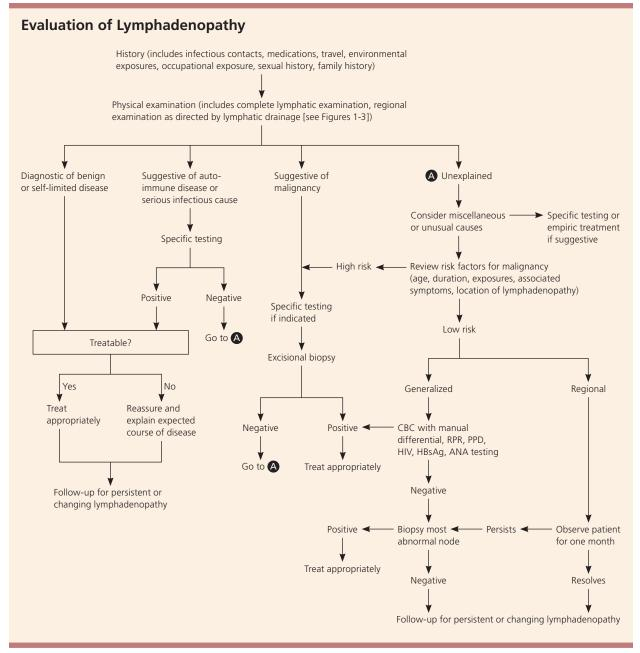

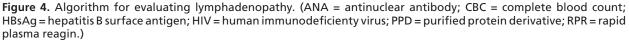

Adapted with permission from Bazemore AW, Smucker DR. Lymphadenopathy and malignancy. Am Fam Physician. 2002;66(11):2109.

and systemic lupus erythematosus. Generalized lymphadenopathy can occur with leukemias, lymphomas, and advanced metastatic carcinomas.³

Diagnostic Approach

Figure 4 provides an algorithm for evaluating lymphadenopathy.² If history and physical examination findings suggest a benign or self-limited process, reassurance can be provided

and follow-up arranged if lymphadenopathy persists. Findings suggestive of infectious or autoimmune etiologies may require specific testing and treatment as indicated. If malignancy is considered unlikely based on history and physical examination, localized lymphadenopathy can be observed for four weeks. Generalized lymphadenopathy should prompt routine laboratory testing and testing for autoimmune and infectious causes.² Radiologic evaluation with computed tomography, magnetic resonance imaging, or ultrasonography may help to characterize lymphadenopathy. The American College of Radiology recommends ultrasonography as the initial imaging choice for cervical lymphadenopathy in children up to 14 years of age and computed tomography for persons older than 14 years.¹⁵ Based on the location of the abnormal nodes, the sensitivity of these modalities for diagnosing metastatic lymph nodes varies; therefore, history and clinical examination must guide selection.¹⁶ If the diagnosis is still uncertain, biopsy is recommended.

In children with acute unilateral anterior cervical lymphadenitis and systemic symptoms, antibiotics may be prescribed. Empiric antibiotics should target *Staphylococcus aureus* and group A streptococci. Options include oral cephalosporins, amoxicillin/ clavulanate (Augmentin), orclindamycin.¹⁷ Corticosteroids should be avoided until a definitive diagnosis is made because treatment could potentially mask or delay histologic diagnosis of leukemia or lymphoma.⁵

Biopsy

Fine-needle aspiration (FNA) and core needle biopsy can aid in the diagnostic evaluation of lymph nodes when etiology is unknown or malignant risk factors are present (*Table 4*^{4,6,10}). FNA cytology is a quick, accurate, minimally invasive, and safe technique to evaluate patients and aid in triage of unexplained lymphadenopathy.¹⁸ If

Table 4. Risk Factors for Malignancy

Age older than 40 years

Duration of lymphadenopathy greater than four to six weeks Generalized lymphadenopathy (two or more regions involved) Male sex

Node not returned to baseline after eight to 12 weeks

Supraclavicular location

Systemic signs: fever, night sweats, weight loss, hepatosplenomegaly White race

Information from references 4, 6, and 10.

a reactive lymph node is likely, core needle biopsy can be avoided, and FNA used alone. Combined, they allow cytologic and histopathologic assessment of lymph nodes. However, the use of both techniques may not be needed because the diagnostic accuracy of FNA in adult populations has been reported to approach 90%, with a sensitivity and specificity of 85% to 95% and 98% to 100%, respectively.^{19,20} False-positive diagnoses are rare with FNA. False-negative results occur secondary to early or partial involvement of lymph nodes, inexperience with lymph node cytology, unrecognized lymphomas with heterogeneity, and sampling errors.²⁰ There are concerns about the reliability of FNA in the diagnosis of diseases such as lymphoma because it is unable to assess lymph node architecture. Regardless, FNA may be a useful triage tool for differentiating benign reactive lymphadenopathy from malignancy.²¹

Open excisional biopsy remains a diagnostic option for patients who do not wish to undergo additional procedures. When selecting nodes for any method, the largest, most suspicious, and most accessible node should be sampled. Inguinal nodes typically display the lowest yield, and supraclavicular nodes have the highest.^{22,23}

This review updates previous articles on this topic by Bazemore and Smucker² and Ferrer.²⁴

Data Sources: A PubMed search was completed in Clinical Queries. Key terms: lymphadenopathy, peripheral, generalized, evaluation, treatment, imaging, management. The search included meta-analyses, randomized controlled trials, clinical trials, and reviews. Also searched were Essential Evidence Plus, the Agency for Healthcare Research and Quality evidence reports, Clinical Evidence, Google Scholar, and the Cochrane database. Reference lists of retrieved articles were also searched. Search dates: September 2015 and July 2016.

The opinions and assertions contained herein are the private views of the authors and are not to be construed as official or as reflecting the views of the U.S. Air Force Medical Department or the U.S. Air Force at large.

The Authors

HEIDI L. GADDEY, MD, is the program director at the Ehrling Bergquist Family Medicine Residency Program, Offutt Air Force Base, Neb.

ANGELA M. RIEGEL, DO, is faculty at the Ehrling Bergquist Family Medicine Residency Program. Address correspondence to Heidi L. Gaddey, MD, Ehrling Bergquist Clinic, 2501 Capehart Road, Offutt Air Force Base, NE 68113. (e-mail: heidi.gaddey@us.af.mil). Reprints are not available from the authors.

REFERENCES

- Fijten GH, Blijham GH. Unexplained lymphadenopathy in family practice. An evaluation of the probability of malignant causes and the effectiveness of physicians' workup. J Fam Pract. 1988;27(4):373-376.
- Bazemore AW, Smucker DR. Lymphadenopathy and malignancy. Am Fam Physician. 2002;66(11):2103-2110.
- 3. Habermann TM, Steensma DP. Lymphadenopathy. *Mayo Clin Proc.* 2000;75(7):723-732.
- King D, Ramachandra J, Yeomanson D. Lymphadenopathy in children: refer or reassure? Arch Dis Child Educ Pract Ed. 2014;99(3):101-110.
- Pangalis GA, Vassilakopoulos TP, Boussiotis VA, Fessas P. Clinical approach to lymphadenopathy. *Semin Oncol.* 1993;20(6):570-582.
- Salzman BE, Lamb K, Olszewski RF, Tully A, Studdiford J. Diagnosing cancer in the symptomatic patient. *Prim Care*. 2009;36(4):651-670.
- Rajasekaran K, Krakovitz P. Enlarged neck lymph nodes in children. *Pediatr Clin North Am*. 2013;60(4):923-936.
- 8. Ferrer R. Lymphadenopathy: differential diagnosis and evaluation. *Am Fam Physician*. 1998;58(6):1313-1320.
- 9. Rosenberg TL, Nolder AR. Pediatric cervical lymphadenopathy. *Otolaryngol Clin North Am.* 2014;47(5): 721-731.
- Chau I, Kelleher MT, Cunningham D, et al. Rapid access multidisciplinary lymph node diagnostic clinic: analysis of 550 patients. *Br J Cancer*. 2003;88(3):354-361.
- Shipchandler TZ, Lorenz RR, McMahon J, Tubbs R. Supraclavicular lymphadenopathy due to silicone breast implants. *Arch Otolaryngol Head Neck Surg.* 2007; 133(8):830-832.
- Oluwole SF, Odesanmi WO, Kalidasa AM. Peripheral lymphadenopathy in Nigeria. Acta Trop. 1985;42(1): 87-96.

- Mauch PM, Kalish LA, Kadin M, Coleman CN, Osteen R, Hellman S. Patterns of presentation of Hodgkin disease. Implications for etiology and pathogenesis. *Cancer.* 1993;71(6):2062-2071.
- Skinner DG, Leadbetter WF, Kelley SB. The surgical management of squamous cell carcinoma of the penis. J Urol. 1972;107(2):273-277.
- 15. American College of Radiology. ACR Appropriateness Criteria: neck mass/adenopathy. https://acsearch.acr.org/ docs/69504/Narrative/. Accessed December 1, 2016
- Dudea SM, Lenghel M, Botar-Jid C, Vasilescu D, Duma M. Ultrasonography of superficial lymph nodes: benign vs. malignant. *Med Ultrason*. 2012;14(4):294-306.
- Meier JD, Grimmer JF. Evaluation and management of neck masses in children. *Am Fam Physician*. 2014;89(5): 353-358.
- Monaco SE, Khalbuss WE, Pantanowitz L. Benign noninfectious causes of lymphadenopathy: a review of cytomorphology and differential diagnosis. *Diagn Cytopathol.* 2012;40(10):925-938.
- Lioe TF, Elliott H, Allen DC, Spence RA. The role of fine needle aspiration cytology (FNAC) in the investigation of superficial lymphadenopathy; uses and limitations of the technique. *Cytopathology*. 1999;10(5):291-297.
- Thomas JO, Adeyi D, Amanguno H. Fine-needle aspiration in the management of peripheral lymphadenopathy in a developing country. *Diagn Cytopathol.* 1999; 21(3):159-162.
- Metzgeroth G, Schneider S, Walz C, et al. Fine needle aspiration and core needle biopsy in the diagnosis of lymphadenopathy of unknown aetiology. *Ann Hematol.* 2012;91(9):1477-1484.
- 22. Steel BL, Schwartz MR, Ramzy I. Fine needle aspiration biopsy in the diagnosis of lymphadenopathy in 1,103 patients. Role, limitations and analysis of diagnostic pitfalls. Acta Cytol. 1995;39(1):76-81.
- Karadeniz C, Oguz A, Ezer U, Oztürk G, Dursun A. The etiology of peripheral lymphadenopathy in children. *Pediatr Hematol Oncol.* 1999;16(6):525-531.
- 24. Ferrer R. Lymphadenopathy: differential diagnosis and evaluation. *Am Fam Physician*. 1998;58(6):1313-1320.