Endometrial Biopsy: Tips and Pitfalls

Pamela M. Williams, MD, Uniformed Services University of the Health Sciences, Bethesda, Maryland Heidi L. Gaddey, MD, David Grant Medical Center, Travis Air Force Base, California

Endometrial biopsy is a safe and efficient method to evaluate the endometrium for a variety of indications, most commonly abnormal uterine bleeding and postmenopausal bleeding. Endometrial biopsy is highly specific for diagnosing atypical hyperplasia and endometrial cancer in postmenopausal women. Pregnancy is the only absolute contraindication to the procedure. The biopsy is performed with an endometrial biopsy catheter that is inserted through the cervix into the uterine cavity. The catheter's piston is then drawn out to create suction. Tissue sampling occurs by rolling the catheter while moving it in and out of the uterine cavity. Nonsteroidal anti-inflammatory drugs can be administered orally before the procedure, and topical lidocaine can be applied to the cervix before starting the procedure to reduce procedure-associated pain. A tenaculum should be applied only if required by cervical mobility or uterocervical angulation because it increases pain and lengthens procedure times. Cramping is a common adverse effect, but serious complications are rare. Patients should be referred for further evaluation if the procedure fails or an insufficient sample is obtained. Postmenopausal women and women with persistent or recurrent symptoms should receive further evaluation even when biopsy results are normal because blind sampling may miss focal lesions. (*Am Fam Physician.* 2020;101(9):551-556. Copyright © 2020 American Academy of Family Physicians.)

Endometrial biopsy is a safe, efficient, and cost-effective method for evaluating the endometrium.^{1,2} This office procedure is commonly performed for evaluation of abnormal uterine bleeding and postmenopausal bleeding; the evaluation may also include imaging studies such as transvaginal ultrasonography, sonohysterography, or hysteroscopy.^{3,4} In postmenopausal women, an endometrial biopsy is 90% sensitive for endometrial cancer and 82% sensitive for atypical hyperplasia; the specificity is nearly 100% for both.⁵ Premenopausal women have similar outcomes.⁶ The current reasonable fair price for this procedure is \$750.⁷

Indications

Premenopausal women with abnormal uterine bleeding who are 45 years or older should have an endometrial biopsy performed as a first-line

CME This clinical content conforms to AAFP criteria for CME. See CME Quiz on page 519.

Author disclosure: No relevant financial affiliations.

Patient information: A handout on this topic is available at https://www.aafp.org/afp/2020/0501/p551-s1.html.

test.⁸ Also, biopsy is recommended for women younger than 45 years with abnormal uterine bleeding and risk factors for endometrial hyperplasia (*Table 1*⁸⁻¹⁰), failed medical management, or persistent bleeding symptoms.^{4,8}

In postmenopausal women with bleeding but no other risk factors for endometrial hyperplasia or cancer, endometrial biopsy or transvaginal ultrasonography is a first-line approach.³ An ultrasound showing an endometrial thickness of 4 mm or less has a greater than 99% negative

BEST PRACTICES IN GYNECOLOGY

Recommendation from the Choosing Wisely Campaign

Recommendation	Sponsoring organization
Do not perform endome-	American Society
trial biopsy for the routine	for Reproductive
evaluation of infertility.	Medicine

Source: For more information on the Choosing Wisely Campaign, see https://www.choosingwisely.org. For supporting citations and to search Choosing Wisely recommendations relevant to primary care, see https:// www.aafp.org/afp/recommendations/search.htm.

Downloaded from the American Family Physician website at www.aafp.org/afp. Copyright © 2020 American Academy of Family Physicians. For the private, noncommercial use of one individual user of the website. All other rights reserved. Contact copyrights@aafp.org for copyright questions and/or permission requests.

SORT: KEY RECOMMENDATIONS FOR PRACTICE

Clinical recommendation	Evidence rating	Comments
Endometrial biopsy should be performed for patients with abnormal uterine bleeding who are 45 years or older, and in younger patients with a significant history of unopposed estrogen exposure, persistent bleeding, or in whom medical management is ineffective. ^{4,8}	С	Expert opinion and consensus guide- lines in the absence of clinical trials
Women with postmenopausal bleeding but no risk factors for endometrial hyperplasia or cancer may have transvaginal ultrasonography or endometrial biopsy as a first-line approach to evaluation. ³	С	Expert opinion and consensus guide- lines in the absence of clinical trials
Do not routinely use oral misoprostol (Cytotec) before endometrial biopsy. ^{21,22}	В	Two randomized controlled trials demonstrating more adverse effects without increased ease of biopsy
Consider using topical lidocaine to reduce procedure-associated pain during endometrial biopsy. ²³	A	Systematic review and meta-analysis of randomized controlled trials with consistent findings showing reduced biopsy-associated pain

A = consistent, good-quality patient-oriented evidence; B = inconsistent or limited-quality patient-oriented evidence; C = consensus, disease-oriented evidence, usual practice, expert opinion, or case series. For information about the SORT evidence rating system, go to https://www.aafp.org/afpsort.

predictive value for endometrial cancer and makes further testing unnecessary.³ Endometrial biopsy before transvaginal ultrasonography alters endometrial thickness and creates echogenic spots that can be misinterpreted as sonographic lesions.¹¹ Endometrial biopsy should be the initial evaluation in women with any risk factors for endometrial cancer or hyperplasia³ (*Table 1*⁸⁻¹⁰). Further evaluation including endometrial biopsy is required for endometrial thickness greater than 4 mm on transvaginal ultrasonography or for any women with persistent or recurrent bleeding.³

Endometrial biopsy is recommended for several clinical situations in the absence of abnormal bleeding. Cervical screening tests that show atypical glandular cells in a patient 35 years or older or who is at risk of endometrial neoplasia or atypical endometrial cells should be followed by endometrial biopsy.¹² Endometrial sampling is recommended as surveillance for women receiving nonsurgical management for endometrial hyperplasia.13 Women with hereditary nonpolyposis colorectal cancer (formerly known as Lynch syndrome) are advised to have endometrial biopsy perfomed every one to two years starting at 30 to 35 years of age because of an elevated lifetime risk of endometrial cancer of up to 61%.14 Table 2 summarizes the indications for endometrial biopsy.^{8-10,12,14,15}

TABLE 1

Risk Factors for Endometrial Hyperplasia and Cancer

Age > 50 years Diabetes mellitus Early menarche Hypertension Infertility Late menopause Nulliparity Obesity Personal or family history of endometrial neoplasia Polycystic ovary syndrome Tamoxifen use Thyroid disease Unopposed estrogen therapy

Information from references 8-10.

The American Society for Reproductive Medicine, as part of the Choosing Wisely campaign, recommends against endometrial biopsy in the routine evaluation of infertility.¹⁶ Incidentally discovered endometrial measurements greater than 4 mm on transvaginal ultrasonography

TABLE 2

Indications for Endometrial Biopsy

Abnormal uterine bleeding

Atypical glandular or endometrial cells on cervical cytology*

Cancer screening (e.g., hereditary nonpolyposis colorectal cancer)

Follow-up and surveillance of previously diagnosed endometrial hyperplasia

Postmenopausal bleeding

*—Per 2012 American Society for Colposcopy and Cervical Pathology consensus guidelines.

Information from references 8-10, 12, 14, and 15.

in postmenopausal women without bleeding should not automatically prompt a biopsy; instead, an assessment of the risk of endometrial hyperplasia and cancer should be completed.³

Contraindications

Table 3 lists contraindications to endometrial biopsy,^{1,17} and pregnancy is the only absolute contraindication. For women with known bleeding diathesis or coagulopathy, referral to a clinician with expertise in this situation should be considered.

Preprocedure Care

A patient history confirming the indication and excluding contraindications to the procedure should be taken. Antibiotic prophylaxis is not recommended, even for patients with known valvular heart disease.¹⁸ Patients may be instructed to take a dose of an oral nonsteroidal anti-inflammatory drug 30 to 60 minutes before the procedure to reduce discomfort from uterine cramping.^{19,20} Routine use of oral misoprostol (Cytotec) is not recommended because it increases procedural adverse effects including uterine cramping, nausea, diarrhea, and abdominal pain without increasing ease or success of the biopsy.^{21,22} Misoprostol may be helpful in patients with cervical stenosis.

Procedure

Pregnancy should be reasonably excluded before beginning the procedure. The medical team should gather and prepare the equipment and

TABLE 3

Contraindications to Endometrial Biopsy

Absolute Pregnancy Relative Cervical stenosis Coagulopathy Obstructing cervical lesion Office procedure difficulties (e.g., body habitus, pelvic organ prolapse, anxiety) Vaginal/cervical/pelvic infection

Adapted with permission from Zuber TJ. Endometrial biopsy. Am Fam Physician. 2001;63(6):1132, with additional information from reference 1.

TABLE 4

Equipment List for Endometrial Biopsy

Nonsterile

10% lidocaine spray or 2% lidocaine gel Absorbent pad to place beneath the patient on the examination table Formalin container (for specimen), appropriately labeled Lubricating jelly Nonsterile gloves Vaginal speculum (plastic or metal) Sterile Cervical dilators Cervical tenaculum Endometrial suction catheter **Ring forceps** Scissors Sterile cleansing swabs Sterile gloves Uterine sound

Information from reference 17.

materials (*Table 4*¹⁷), obtain informed consent, and perform a time-out before the procedure.¹⁷ The biopsy may be done with an intrauterine device in place.

With the patient in the lithotomy position, a bimanual examination is performed wearing nonsterile gloves to determine the size and position of the uterus. Insertion of an appropriately sized speculum helps to visualize and center the cervix.

The cervix may be anesthetized with topical anesthet-

ics (e.g., 10% lidocaine spray, 2% lidocaine gel) three minutes before starting the procedure to reduce pain from cervical manipulation and uterine contractions.²³ One study using topical benzocaine did not demonstrate a reduction in pain scores; however, recent trials have found a significant reduction in procedure-associated pain among patients treated with topical lidocaine.²³⁻²⁷ The cervix should be cleansed with an antiseptic solution using a ringed forceps to assist with the application.

Sterile gloves should be worn for the procedure. The physician probes the cervix with a sterile uterine sound to assess the uterine depth and direction. The depth, typically 6 to 8 cm, is indicated by the gradations on the sound. Shorter measured lengths suggest that the sound has not passed the internal cervical os. Steady, gentle pressure is typically required to insert the sound through a closed internal os. This step, and the subsequent biopsy, often may be accomplished without the use of a tenaculum.28 Using a tenaculum increases pain and is associated with longer procedure times.²⁸ If the cervix is too mobile or the uterocervical angle too marked, a tenaculum should be applied to the anterior lip of the cervix, then gently pulled outward to stabilize the cervix and straighten the uterocervical angle. The patient should be warned before the tenaculum is placed. If insertion is unsuccessful, a cervical dilator may be used to open the cervical os.

Next, the physician should insert the endometrial biopsy catheter through the cervical canal and advance it to the uterine fundus according to the depth obtained from sounding. The physician should avoid contamination from vaginal tissue. A pressure release may be detected after passing through the internal cervical os, and the next resistance felt will be the fundus. Traction on the tenaculum, if used, should then be released. With the sheath positioned within the uterine cavity and stabilized with the thumb and index finger of one hand, the internal piston on the catheter is rapidly and fully withdrawn the full permissible distance to create suction at the catheter tip. The catheter is then continuously rotated 360 degrees by rolling or twirling the sheath between two fingers while simultaneously moving the catheter between the uterine fundus and the internal cervical os using an in and out motion (*Figure 1*).¹⁷ To maintain the vacuum within the sample pipelle, the physician must ensure

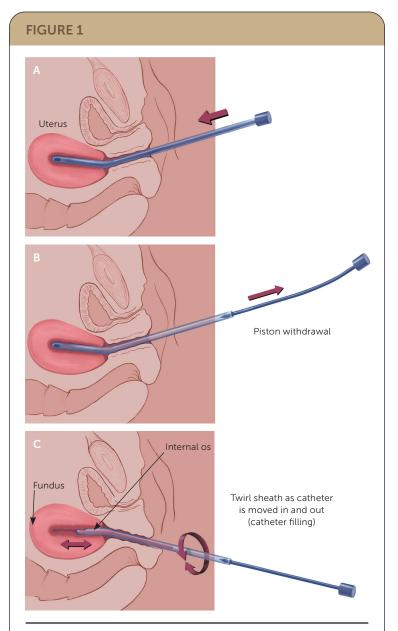

(A) Endometrial biopsy catheter is inserted into the uterine fundus until resistance is felt. (B) Once the catheter is in the uterine cavity, the internal piston is fully withdrawn. (C) A 360-degree rolling or twirling motion is used as the catheter is moved between the uterine fundus and the internal os of the cervix.

Illustration by Renee Cannon

Reprinted with permission from Zuber TJ. Endometrial biopsy. Am Fam Physician. 2001;63(6):1133.

that the distal tip containing the curette opening does not exit the endometrial cavity. Three or four up and down passes are recommended to obtain adequate tissue and reduce the probability of an insufficient sample for diagnosis.

When the catheter is filled with tissue, the physician fully withdraws the device, taking care not to contaminate the tip. The tip of the catheter can be cut off using scissors to aid in expelling the sample, but this is not required. The piston is fully advanced into the sheath to evacuate the sample into a formalin container. Biopsy material will appear as a dark red tissue core and should not disintegrate in formalin. Material that disintegrates in the sample container is likely blood instead of endometrial tissue. If the sample appears insufficient, the procedure may be repeated using either a new catheter or the original one if it is intact and uncontaminated.

The tenaculum is carefully removed, and the cervix is observed for bleeding at the site of placement. Bleeding can be stopped with pressure using a cotton swab, or with silver nitrate or ferric subsulfate added if necessary. Before removal of the vaginal speculum, all residual blood and antiseptic cleansing solution should be cleaned from the cervix and vaginal vault.

Postprocedure Care and Complications

The patient should stay in a semirecumbent position for a few minutes to minimize the likelihood of a vasovagal reaction. If the patient is not light-headed or reporting heavy bleeding, she can be discharged. Cramping may be managed with nonsteroidal anti-inflammatory drugs. The patient should be instructed to report any fever, persistent cramping, abdominal pain, or bleeding heavier than a period occurring within 24 to 48 hours of the biopsy.⁹

Few complications occur with endometrial biopsy; abdominal cramping and false-negative results are most common.¹ Rare complications include excessive bleeding, tenaculum-associated cervical tears, vasovagal reaction, uterine or cervical perforation, and infection.^{9,17}

Results and Follow-up

Insufficient samples are common in postmenopausal women. Insufficient samples have been reported in an average of 31% of samples, with studies reporting rates between 1% and 53%. A failure to obtain any tissue occurs in 11% of samples.⁵ Contributing factors for insufficient samples include cervical stenosis, uterine prolapse, focal endometrial pathology (e.g., uterine polyps, submucosal fibroids), and endometrial atrophy.^{1,5} A patient should be referred for further evaluation if office sampling fails or is inadequate.⁵

No further evaluation is indicated for normal biopsy results in premenopausal women.^{8,9,17} Further evaluation is recommended in all women with postmenopausal bleeding and a normal biopsy because of low sampling accuracy.⁵ Blind sampling may miss focal lesions; therefore, further evaluation is needed when symptoms persist or recur despite a normal biopsy result.^{5,8}

This article updates a previous article on this topic by ${\rm Zuber.}^{\rm 17}$

Data Sources: A PubMed search was completed using the key words endometrial biopsy, endometrial sampling, abnormal uterine bleeding, postmenopausal bleeding, dysfunctional uterine bleeding, and endometrial cancer. Additional searches included the Cochrane database, Agency for Healthcare Research and Quality, Essential Evidence Plus, and the U.S. Preventive Services Task Force. Search dates: February 2019, July 2019, and February 2020.

The contents of this article are solely the views of the authors and do not necessarily represent the official views of the Uniformed Services University of the Health Sciences, the U.S. Air Force, the U.S. Army, the U.S. Navy, the U.S. military at large, the U.S. Department of Defense, or the U.S. government.

The Authors

PAMELA M. WILLIAMS, MD, FAAFP, is the associate dean for student affairs and an associate professor in the Department of Family Medicine at the Uniformed Services University of the Health Sciences, Bethesda, Md.

HEIDI L. GADDEY, MD, is the director of medical education and the designated institutional official at David Grant Medical Center, Travis Air Force Base, Calif.

Address correspondence to Pamela M. Williams, MD, C1020A, 4301 Jones Bridge Rd., Bethesda, MD 20814 (email: pamela.williams@usuhs.edu). Reprints are not available from the authors.

References

^{1.} Narice BF, Delaney B, Dickson JM. Endometrial sampling in low-risk patients with abnormal uterine bleeding: a systematic review and meta-synthesis. *BMC Fam Pract.* 2018; 19(1):135.

ENDOMETRIAL BIOPSY

- Yi Y, Bryce CL, Adambekov S, et al. Cost-effectiveness analysis of biopsy strategies for endometrial cancer diagnosis in women with postmenopausal bleeding: Pipelle sampling curette versus dilatation and curettage. *Gynecol Oncol.* 2018;150(1):112-118.
- ACOG committee opinion no. 734: the role of transvaginal ultrasonography in evaluating the endometrium of women with postmenopausal bleeding. *Obstet Gynecol.* 2018;131(5):e124-e129.
- American College of Obstetricians and Gynecologists. ACOG committee opinion no. 557: management of acute abnormal uterine bleeding in nonpregnant reproductive-aged women. Obstet Gynecol. 2013;121(4):891-896.
- 5. van Hanegem N, Prins MM, Bongers MY, et al. The accuracy of endometrial sampling in women with postmenopausal bleeding: a systematic review and meta-analysis. *Eur J Obstet Gynecol Reprod Biol.* 2016;197:147-155.
- Dijkhuizen FP, Mol BW, Brölmann HA, et al. The accuracy of endometrial sampling in the diagnosis of patients with endometrial carcinoma and hyperplasia: a meta-analysis. *Cancer.* 2000;89(8):1765-1772.
- 7. Healthcare Bluebook. Uterine biopsy. Accessed January 30, 2020. https://healthcarebluebook.com/
- Committee on Practice Bulletins—Gynecology. Practice bulletin no. 128: diagnosis of abnormal uterine bleeding in reproductive-aged women. *Obstet Gynecol.* 2012;120(1): 197-206.
- Endometrial biopsy: American College of Nurse-Midwives. J Midwifery Womens Health. 2017;62(4):502-506.
- Braun MM, Overbeek-Wager EA, Grumbo RJ. Diagnosis and management of endometrial cancer. *Am Fam Physician*. 2016;93(6):468-474. Accessed March 14, 2020. https://www.aafp.org/afp/2016/0315/p468.html
- 11. Van den Bosch T, Van Schoubroeck D, Ameye L, et al. Ultrasound examination of the endometrium before and after Pipelle endometrial sampling. *Ultrasound Obstet Gynecol.* 2005;26(3):283-286.
- Massad LS, Einstein MH, Huh WK, et al.; 2012 ASCCP consensus guidelines conference. 2012 updated consensus guidelines for the management of abnormal cervical cancer screening tests and cancer precursors. *Obstet Gynecol.* 2013;121(4):829-846.
- Trimble CL, Method M, Leitao M, et al.; Society of Gynecologic Oncology Clinical Practice Committee. Management of endometrial precancers. *Obstet Gynecol.* 2012; 120(5):1160-1175.
- Committee on Practice Bulletins–Gynecology; Society of Gynecologic Oncology. ACOG practice bulletin no. 147: Lynch syndrome. *Obstet Gynecol*. 2014;124(5):1042-1054.
- Nicholls-Dempsey L, Kamga-Ngande C, Bélisle S, et al. Endometrial biopsy in an outpatient gynaecological set-

ting: overinvestigation. J Obstet Gynaecol Can. 2018; 40(10):1309-1314.

- 16. Choosing Wisely. American Society for Reproductive Medicine. Don't perform endometrial biopsy in the routine evaluation of infertility. Accessed July 12, 2019. http://www.choosingwisely.org/clinician-lists/americansociety-reprodutive-medicine-endometrialbiopsy-to-evaluate-infertility/
- 17. Zuber TJ. Endometrial biopsy. *Am Fam Physician*. 2001; 63(6):1131-1135. Accessed March 14, 2020. https://www.aafp.org/afp/2001/0315/p1131.html
- Nishimura RA, Otto CM, Bonow RO, et al. 2017 AHA/ ACC focused update of the 2014 AHA/ACC guideline for the management of patients with valvular heart disease: a report of the American College of Cardiology/American Heart Association task force on clinical practice guidelines. *Circulation*. 2017;135(25):e1159-e1195.
- 19. Guzel Al, Kuyumcuoglu U, Celik Y. Comparative effect of lornoxicam and paracetamol in pain relief in endometrial sampling. *J Exp Ther Oncol.* 2012;9(4):317-320.
- Somchit W, Lertkhachonsuk AA, Vallipakorn SA. Naproxen for pain relief during endometrial biopsy: a randomized controlled trial. J Med Assoc Thai. 2015;98(7):631-635.
- Perrone JF, Caldito G, Mailhes JB, et al. Oral misoprostol before office endometrial biopsy. *Obstet Gynecol.* 2002; 99(3):439-444.
- 22. Crane JMG, Craig C, Dawson L, et al. Randomized trial of oral misoprostol before endometrial biopsy. *J Obstet Gynaecol Can.* 2009;31(11):1054-1059.
- 23. Abbas AM, Samy A, El-Naser Abd El-Gaber Ali A, et al. Medications for pain relief in outpatient endometrial sampling or biopsy: a systematic review and network meta-analysis. *Fertil Steril.* 2019;112(1):140-148.e12.
- 24. Einarsson JI, Henao G, Young AE. Topical analgesia for endometrial biopsy: a randomized controlled trial. *Obstet Gynecol.* 2005;106(1):128-130.
- 25. Aksoy H, Aksoy U, Ozyurt S, et al. Effect of lidocaine spray in pain management during office-based endometrial sampling: a randomised placebo-controlled trial. *J Obstet Gynaecol.* 2016;36(2):246-250.
- Luangtangvarodom W, Pongrojpaw D, Chanthasenanont A, et al. The efficacy of lidocaine spray in pain relief during outpatient-endometrial sampling: a randomized placebo-controlled trial. *Pain Res Treat*. 2018;1238627.
- 27. Karaca I, Yapca OE, Adiyeke M, et al. Effect of cervical lidocaine gel for pain relief in Pipelle endometrial sampling. *Eurasian J Med.* 2016;48(3):189-191.
- Kucukgoz Gulec U, Khatib G, Guzel AB, et al. The necessity of using tenaculum for endometrial sampling procedure with pipelle: a randomized controlled study. *Arch Gynecol Obstet*. 2014;289(2):349-356.